

## A Systematic Approach To Abnormal Chest Images: Radiographs And Computed Tomograms

Les Folio, DO, MPH  
Col, USAF, MC, SFS

Assistant Professor, Radiology and Radiological Sciences  
MS-4 Radiology Clerkship Director  
Assistant Chair for Military Radiology  
Uniformed Services University of the Health Sciences

## Overview

### Presentation Format



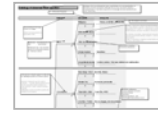

### CXR interpretive process

Clinical reasoning:  
ID CD  
Search pattern:  
(ABCD'S)<sup>2</sup>  
Systematic process: Volumes  
Patterns location: DD

### Major CXR Patterns

**Mass**  
**Consolidative**  
**Interstitial**  
**Vascular**  
**Airway**

### Summary

Definitions  
Patterns  
DDG  
DDS  
Cases, examples



Overview

## Presentation Format

- Methodical image interpretation
  - In class, conference, communications and in practice
- Reference to XL algorithm:
  - 60,000-foot aerial view
  - Rather than GPS to specific differential dx
  - Eventually available on Palm and CE as AI
- Map throughout presentation to know topic
  - TX vs. FL, not meant to be read in presentation



Algorithm

Yellow-bordered topic heading

Overview

## DEFINITIONS, EXAMPLE REFERENCES

- Pattern - seen on images
  - 5 major categories
- Disease - seen on specimens
- DDG: Differential Diagnosis, General
- DDS: Differential Diagnosis, Specific

References throughout, on MS 2 radiology schedule:

[http://rad.usuhs.mil/rad/handouts/ms-2\\_final.html](http://rad.usuhs.mil/rad/handouts/ms-2_final.html)

Case Studies: <http://rad.usuhs.mil/rad/handouts/feigin/abnlcxl/myindex.htm>

3 D anatomy:

<http://vertex.biostr.washington.edu/cgi-bin/DA/imageform>

Overview

## Systematic Process, Methodical

- Lung volumes
  - Big vs. small (think obstructive vs. restrictive)
- Location/ distribution
  - Upper, mid and/ or lower lung fields
  - Focal vs. diffuse. If focal, where, what shape (atelectasis?)
- Patterns (type of opacity)
- DD General, then specific with clinical/ history

Refer to previous studies, when available!

Overview

## Map

- Chest algorithm
- Pattern – is seen on images
  - The 5 major patterns (**BOLDFACE**)
- Disease – seen on path specimens
- DDG: Differential Diagnosis, General
- DDS: Differential Diagnosis, Specific



Overview



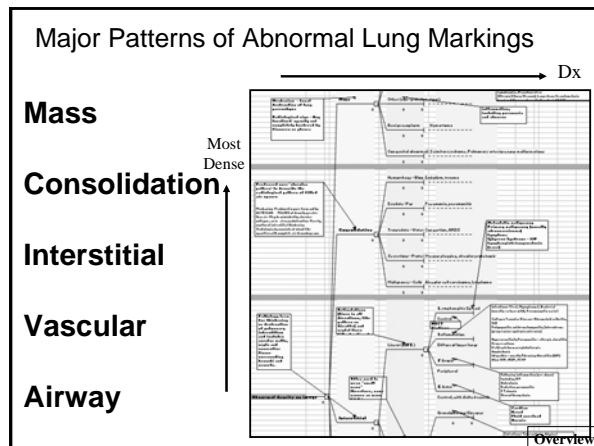

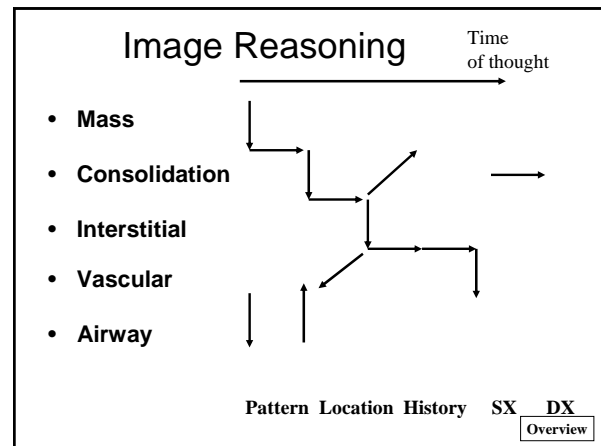

### Mass

- **Mechanism** - Local destruction of lung parenchyma
- **Radiological sign** - Any localized opacity not completely bordered by fissures or pleura

Mass

### Mass Differential Diagnosis

- Malignancy - Primary or secondary
- Granulomatous disease
  - Infectious or noninfectious
  - Active or inactive
- Other inflammation
  - including pneumonia; abscess
- Benign neoplasm
- Congenital abnormality

Mass

### MedPix 3167

Mass

### Bronchogenic carcinoma 3167

- **FINDINGS:**  
A cavitated round opacity is present at the right lung base. It overlies the back of the heart shadow on the lateral view. There are nodular opacities inside the cavity and an air-fluid level is also visible. The location is thus right lower lobe, with possible involvement of the posterior portion of the middle lobe.
- **PATTERN:**  
The definition of a mass is satisfied.
- **DIFFERENTIAL DIAGNOSIS:**  
Malignancy is favored over inflammation because of the irregularity of the inner wall of the cavity. The air-fluid level is not useful in differential diagnosis; it indicates only that the bronchus connected to the mass is either partially or intermittently obstructed.

Mass



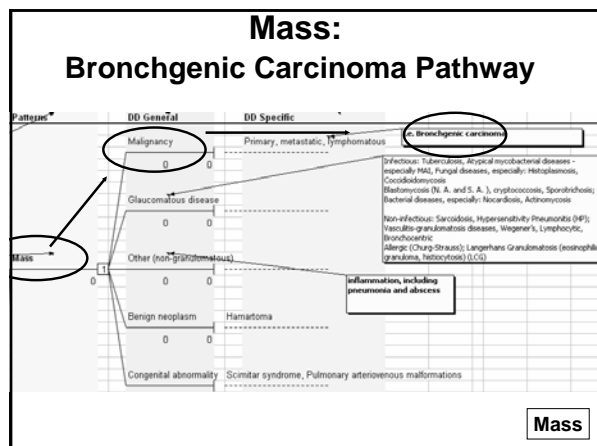

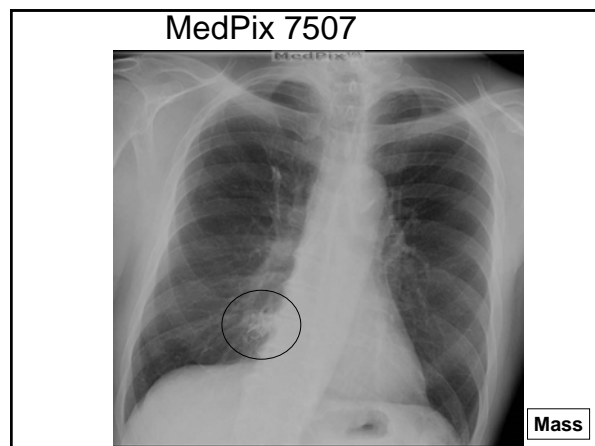

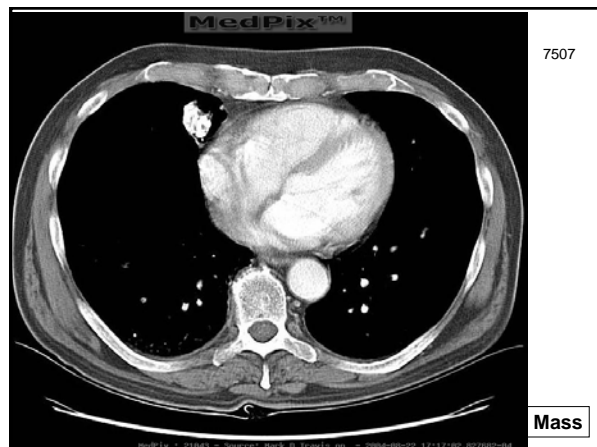

- ### Pulmonary Hamartoma
- Hamartomas are benign neoplasms
    - 90% found in lung
  - 5% of all solitary lung nodules.
  - CR demonstrate well-circumscribed peripheral rounded or lobulated tumor.
  - Frequently contain cartilage with fibrous connective tissue and various amounts of fat, smooth muscle, and seromucous glands.
  - Approximately 30% contain calcium usually of the "popcorn" variety.
  - Seen most commonly in 4th and 5th decades of life.
  - They are rare in children.
- Mass**

- ### Mass Considerations: Calcifications
- Crucial appearance characteristics for inactivity
  - **-Calcification**
    - Central, lamellar
  - **Evolution**
    - 2 year stability or regression
- Mass**





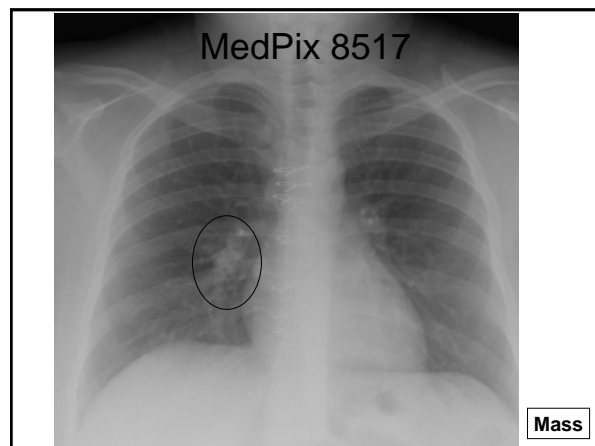

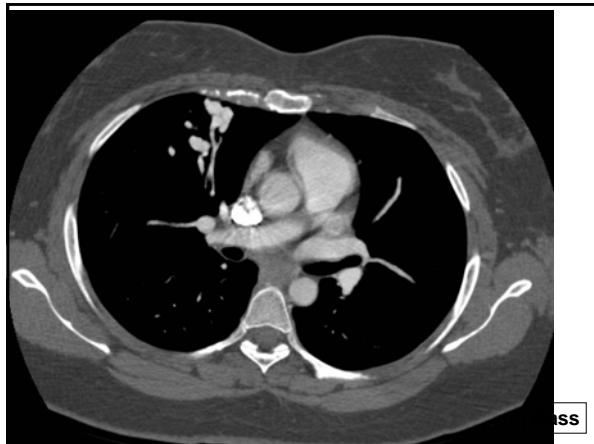

## Pulmonary Arteriovenous Malformation

- Pulmonary AVM's are abnormal connections between the pulmonary arteries and veins.
- They are single in 65%, multiple in 35%. Twice as common in women than men, the majority are **congenital** and are found in the lower lobes.
- Significantly, nearly 70% are associated with Hereditary Hemorrhagic Telangiectasia (Rendu-Osler-Weber disease), an autosomal dominant condition involving multiple AVM's in the brain, lung, skin, and liver.

Mass

## Mass Considerations

### Clinical variables

- Age
- Symptoms and signs

### Risk factors

- Smoking
- Occupation, exposure
- Previous carcinoma
- Concurrent disease

### Note:

Mass DD included in some vascular and nodular patterns  
And the other way around: shades of grey

Mass

- MedPix 5764



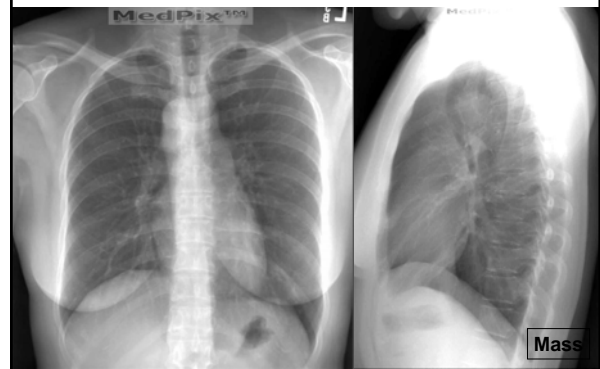

Mass



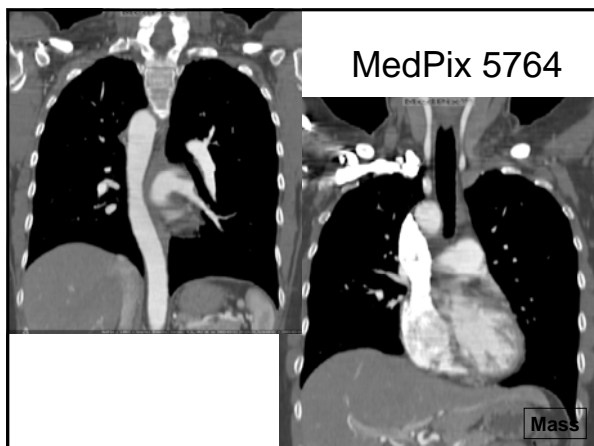

MedPix 5764

Mass

## Findings MedPix 5764

- Chest plain film: Right sided aortic arch, the lateral view shows an opacity located posterior to the esophagus and anterior displacement of the trachea.

Barium swallow: Extrinsic compression on the posterior wall of the esophagus.

Chest CT: Right sided arch and an aberrant left subclavian artery arising from a large aortic diverticulum and traveling posterior to the esophagus causing compression on the posterior esophageal wall.

Mass



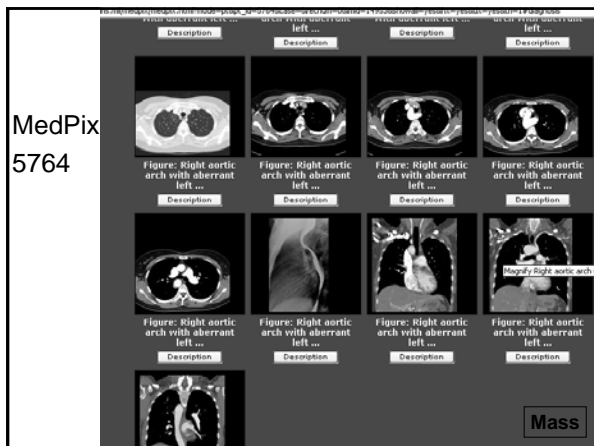

## Consolidative (Alveolar) Pattern

### Mechanism

- Produced in pure form by **ALVEOLAR FILLING of density greater than air**
- May be mimicked by alveolar collapse, as in airway obstruction
- Rarely, manifests w confluent interstitial thickening

Consolidative

## Consolidative (alveolar) Pattern *Radiological signs:*

Fluffy, cloud-like, coalescent opacities  
Can get sharp edges when limited by fissures or pleura  
Complete air bronchograms  
Distribution: lobar  
Obliterates pulmonary vasculature  
Differentiates from "ground glass"



Consolidative

## Consolidative (alveolar) Pattern: Differential Diagnosis

- Hemorrhage - **BLOOD** - embolism, trauma
- Exudate - **PUS** - pneumonia, pneumonitis
- Transudate - **WATER** - congestion, ARDS
- Secretions - **PROTEIN** - Mucous plugging, Alveolar proteinosis
- Malignancy - **CELLS** - Alveolar cell carcinoma, Lymphoma



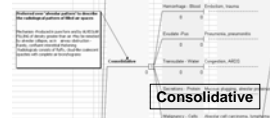

Consolidative



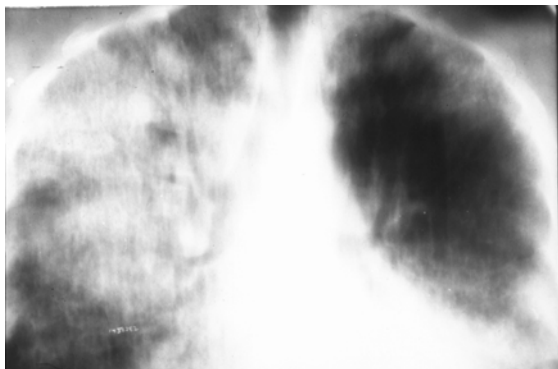

Consolidative



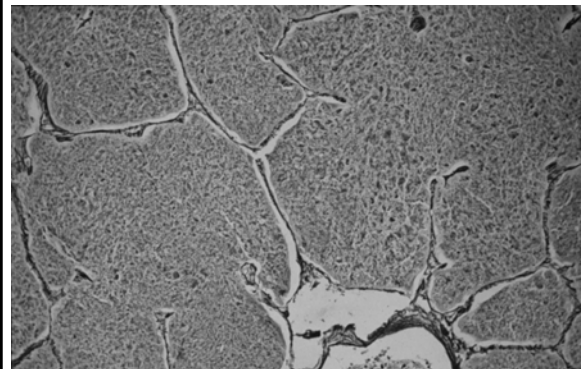

Consolidative



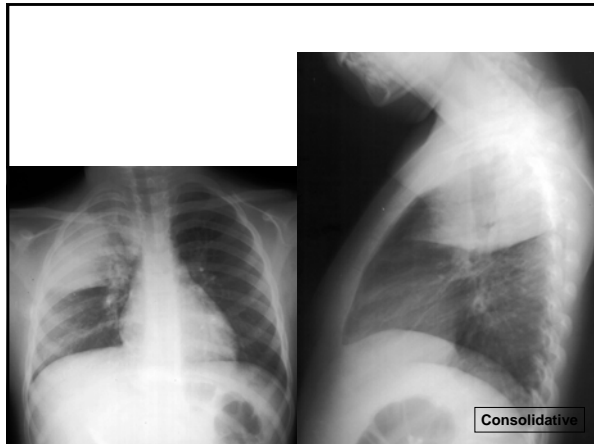

## RUL Pneumonia

- Large area of opacification on the frontal view has both major and minor fissures as its inferior border.
- The lateral view demonstrates nicely the fissures of the right lung. Both RML and RLL remain well aerated.
- MSU Top 10 CXR dx  
– [www.rad.msu.edu/.../im\\_tutor/images/](http://www.rad.msu.edu/.../im_tutor/images/)

Consolidative

## Bacterial pneumonia

- *Streptococcus pneumoniae* is the most common cause of bacterial pneumonia
- May present with mild to severe symptoms, including shaking chills, chattering teeth, severe chest pain, and a cough productive of rust-colored or greenish sputum
- May be febrile, diaphoretic, tachypneic, dyspneic, and/or cyanotic.

Consolidative

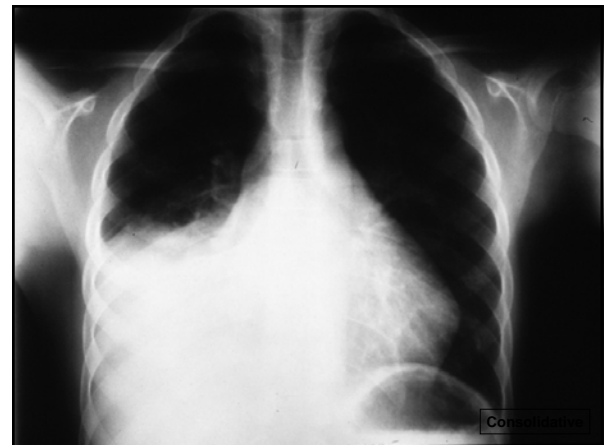

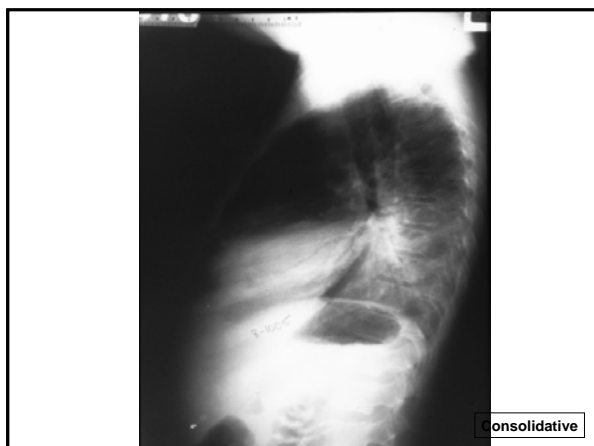

## INTERSTITIAL PATTERN

- Mechanism:
  - Thickening of lung interstices
  - Architectural destruction of interstitium
- Appearance: Lines, reticulations
  - That are not vasculature; in addition of



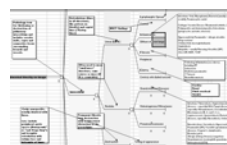

Interstitial



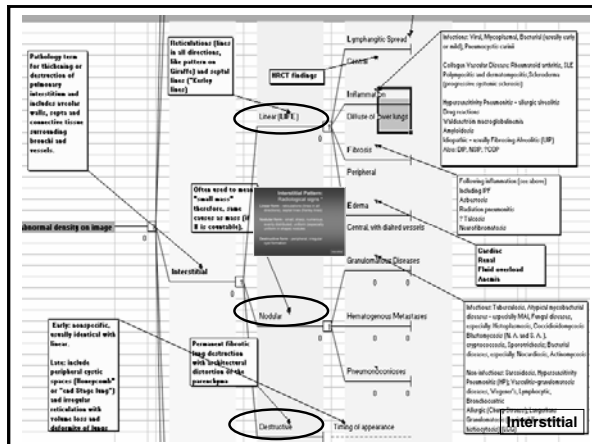

### Interstitial Pattern: Radiological signs \*

**Linear form** - reticulations (lines in all directions), septal lines (Kerley lines)

**Nodular form** - small, sharp, numerous, evenly distributed, uniform (especially uniform in shape) nodules

**Destructive form** - peripheral, irregular cyst formation

**Interstitial**





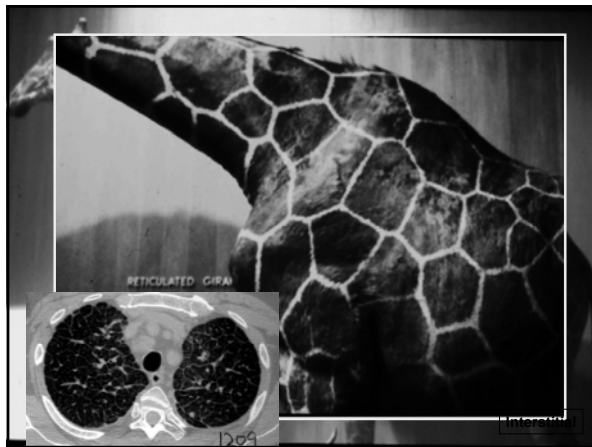

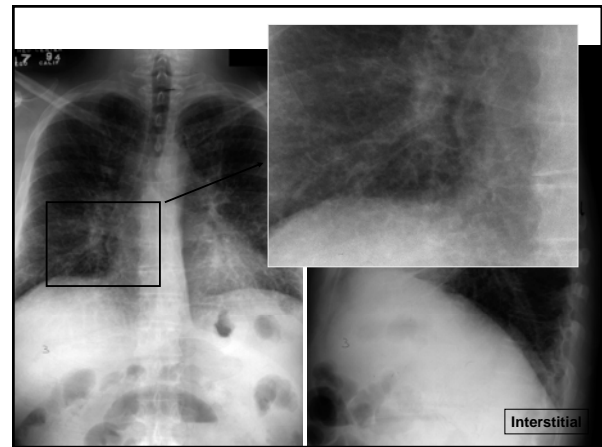

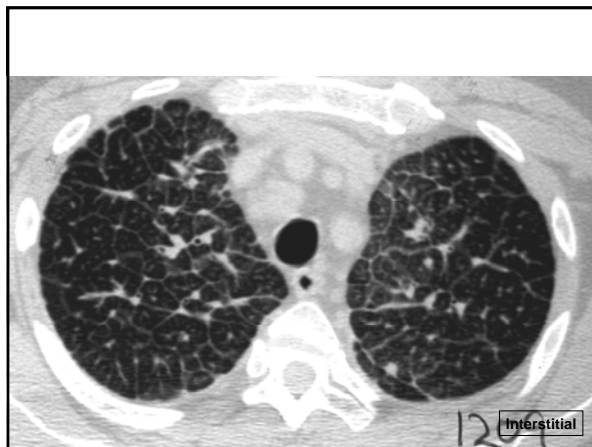

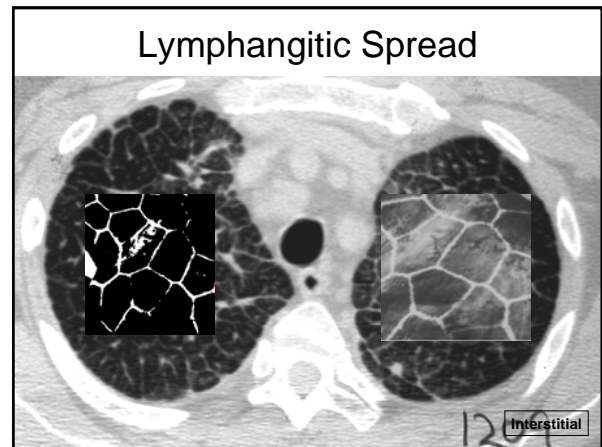

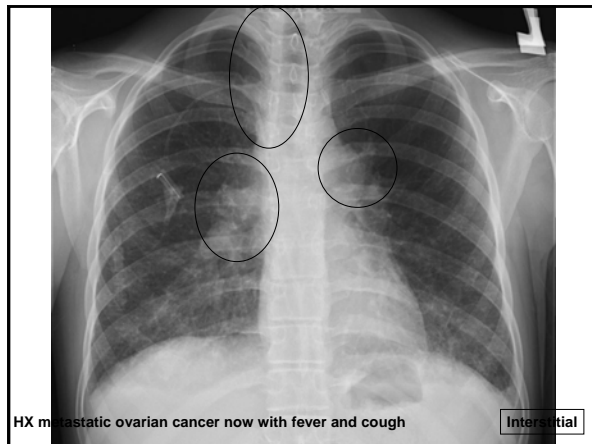

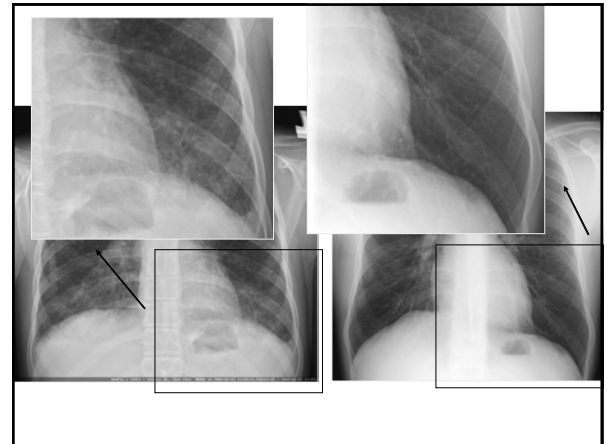

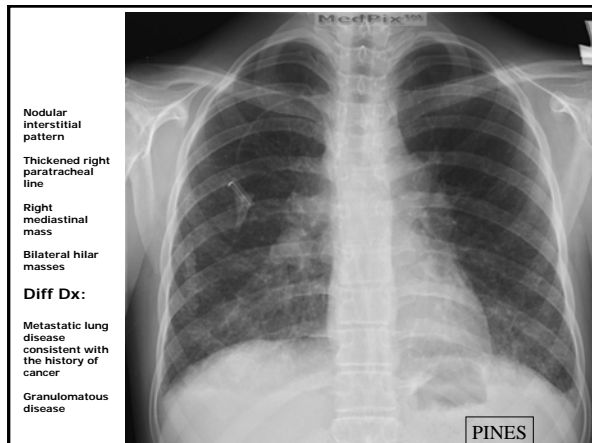

## Small-cell cancer of the ovary with distant metastases

- MedPix 5674, interstitial pattern, mass, thick rt paratracheal line on PA



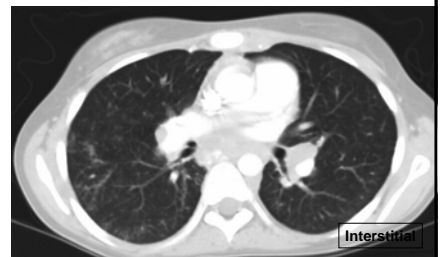

## Interstitial Pattern Cont. Differential Diagnosis

- Linear form - LIFE lines

- Lymphangitic spread of malignancy
- Inflammation
- Fibrosis
- Edema



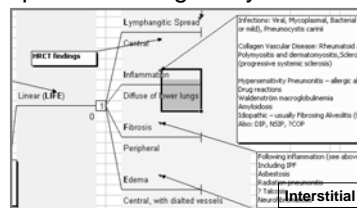

## LINEAR INTERSTITIAL PATTERN Specific Differential Diagnosis

- LYMPHANGITIC SPREAD

### – Metastatic malignancy

- Primary malignancy – usually adenocarcinoma
- Lymphoma (rarely)
- Sjogrens syndrome – LIP
- Lymphangioleiomyomatosis (rare)



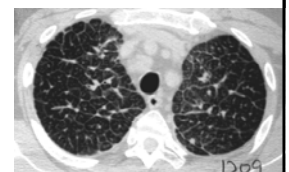

Patterns → Interstitial → LIFE



## LINEAR INTERSTITIAL PATTERN

### Specific Differential Diagnosis

#### INFLAMMATION

##### Infections

- Viral
- Mycoplasma
- Bacterial (usually early or mild)
- Pneumocystis carinii

##### Collagen Vascular Disease

- Rheumatoid arthritis
- SLE
- Polymyositis and dermatomyositis
- Scleroderma (progressive systemic sclerosis)

##### Hypersensitivity Pneumonitis – allergic alveolitis

##### Drug reactions

- Waldenström macroglobulinemia
- Amyloidosis

##### Idiopathic – usually Fibrosing Alveolitis (UIP)

Also: DIP, NSIP, ?COP



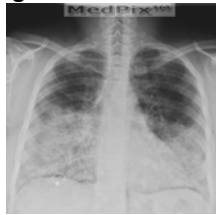

PAP

Patterns → Interstitial → LIFE

## LINEAR INTERSTITIAL PATTERN

### Specific Differential Diagnosis

#### • FIBROSIS

#### Following inflammation

##### Including IPF

##### Asbestosis

##### Radiation pneumonitis

##### ? Talcosis

##### Neurofibromatosis

##### Hypersensitivity Pneumonitis



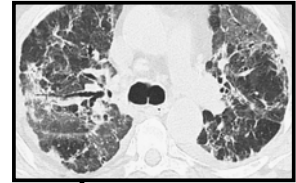

Patterns → Interstitial → LIFE

## Idiopathic Pulmonary Fibrosis



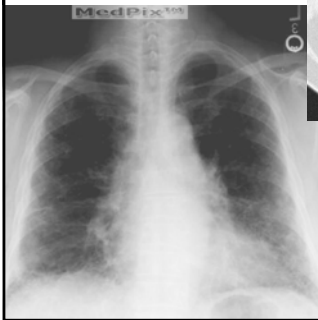

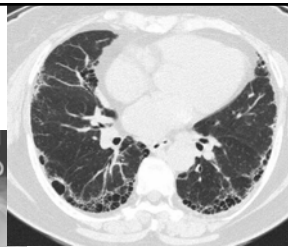

• MedPix

Patterns → Interstitial → LIFE

## LINEAR INTERSTITIAL PATTERN

### Specific Differential Diagnosis

#### EDEMA

Mnemonic: NOT CARDIAC:

- Cardiac
- Renal
- Fluid overload
- Anemia
- Near drowning
- Oxygen therapy
- Transfusion or Trauma (fat embolism)
- Central nervous system disorder
- Allergic alveolitis
- Renal failure
- Drugs
- Inhaled toxins
- Aspiration or ARDS or Altitude sickness
- Contusion

Patterns → Interstitial → LIFE

MedPix 9067 (COW);

HX: 17 y/o M in ED w Heroin overdose



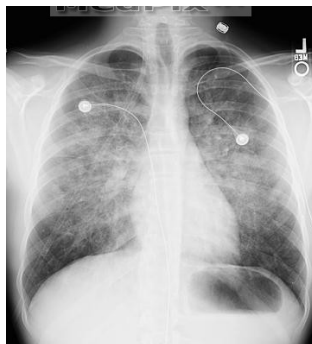

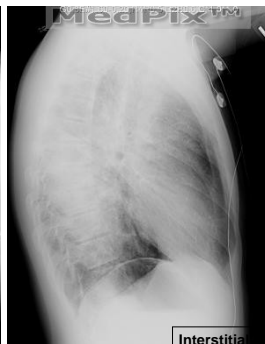

Interstitial

## Findings, DX

- Bilateral patchy diffuse opacities predominantly in mid to upper lung fields
- DDG:
- Noncardiogenic pulmonary edema
- Cardiogenic pulmonary edema
- Allergic reaction
- Lymphangitic spread
- DDS:
- Noncardiogenic Pulmonary Edema

[http://rad.usuhs.mil/medpix/parent.php3?mode=cowpt&pt\\_id=9067&case=&recnum=0&imid=27311&showall=yes&hx=yes&dx=yes&th=1#diagnosis](http://rad.usuhs.mil/medpix/parent.php3?mode=cowpt&pt_id=9067&case=&recnum=0&imid=27311&showall=yes&hx=yes&dx=yes&th=1#diagnosis)

<http://radiographics.rsnajnl.org/cgi/content/full/19/6/1507>

Interstitial

## Interstitial Pattern Cont. Differential Diagnosis

- **Nodular form**

Granulomas  
Hematogenous spread of malignancy  
Pneumoconiosis

Since nodules are essentially small masses,  
include mass differential

Patterns → Interstitial → Nodular

Squamous cell carcinoma  
identified by open lung  
biopsy after failed  
transbronchial biopsy.

Differential:  
Miliary TB  
Viral pneumonia  
Metastatic carcinoma  
Sarcoidosis

MedPix 2589

[http://rad.usuhs.mil/medpix/medpix.html?mode=pt&pt\\_id=2589&case=&recnum=1222&imid=1125&find=1&ddx=-1&showall=yes&hx=&th=1&dx=-1#diagnosis](http://rad.usuhs.mil/medpix/medpix.html?mode=pt&pt_id=2589&case=&recnum=1222&imid=1125&find=1&ddx=-1&showall=yes&hx=&th=1&dx=-1#diagnosis)

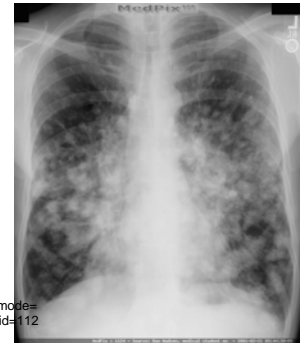

## MedPix 2589



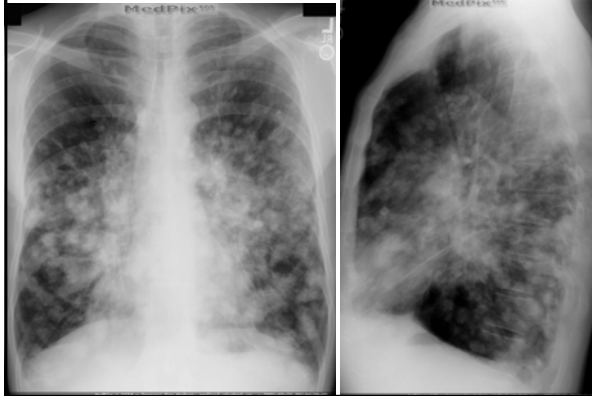

## INTERSTITIAL PATTERN: Nodular Specific Differential Diagnosis

Granulomatous Diseases: Infectious:  
Tuberculosis (miliary example below)  
Atypical mycobacterial diseases -  
especially MAI



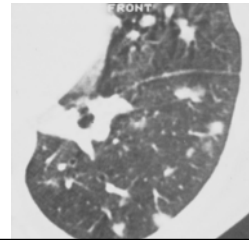

Patterns → Interstitial → Nodular

## Active Pulmonary TB: MedPix



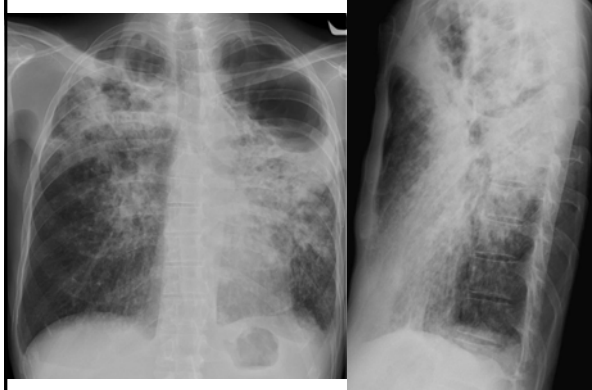

## INTERSTITIAL PATTERN: Nodular Specific Differential Diagnosis

Granulomatous Diseases  
Fungal diseases, especially:  
Histoplasmosis  
Coccidioidomycosis  
Blastomycosis (N. A. and S. A. )  
Cryptococcosis  
Sporotrichosis  
Bacterial diseases, especially:  
Nocardiosis  
Actinomycosis

Patterns → Interstitial → Nodular

## INTERSTITIAL PATTERN: Nodular Specific Differential Diagnosis

### Granulomatous Diseases

#### Non-infectious

Sarcoidosis

Hypersensitivity Pneumonitis (HP)

Vasculitis-granulomatosis disease

Wegener's

Lymphocytic

Bronchocentric

Allergic (Churg-Strauss)

Langerhans Granulomatosis (LGS)



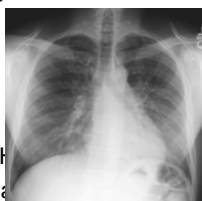

Patterns → Interstitial → Nodular

MedPix  
4017



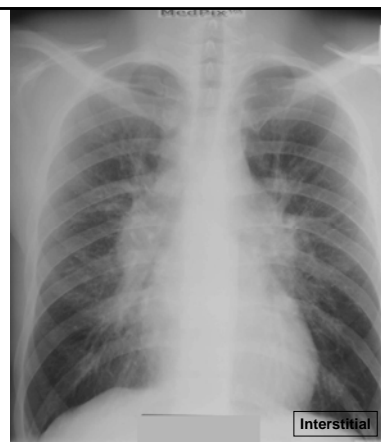

Interstitial

## Sarcoid MedPix 4017

- A granulomatous disease of unclear etiology, most commonly recognized by its thoracic manifestations of interstitial lung disease and hilar and mediastinal adenopathy.
- A multisystem disease, with histologic evidence of **sarcoid** involvement of the liver and spleen seen in 50-80% of all surgical specimens, although most cases do not result in organ dysfunction.

Interstitial

## Pneumoconioses

### • B CHAOS:

- Berylliosis
- Coal worker's Pneumoconioses
- Hard metal disease
- Asbestosis
- Others
- Silicosis



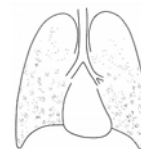

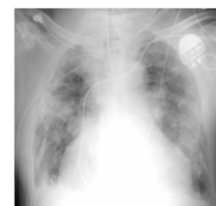

Patterns → Interstitial → Nodular

## Interstitial Pattern

### Destructive form

- Early appearance is nonspecific
- Late findings include peripheral cystic spaces
  - Honeycomb or "End Stage Lung" with volume loss and deformity of lungs

Patterns → Interstitial → Destructive

## Miliary Nodular

### INTERSTITIAL PATTERN MedPix

#### • TEMPEST

T TB, FUNGAL, VIRAL PNEUMONIAS  
E EG  
M METS (THYROID, RENAL)  
P PNEUMOCONIOSES, PARASITES  
E EMBOLISM OF OILY CONTRAST  
(LIPOID PNEUMONIA)  
S SARCOIDOSIS, SILICOSIS  
T TUBEROUS SCLEROSIS

Interstitial

## VASCULAR PATTERN

- **Mechanism** - increased or decreased perfusion altering diameter of pulmonary vessels

**Radiological signs** - changes in diameter of specific vessels



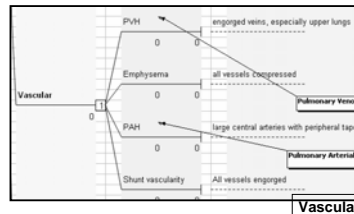

## Vascular Pattern DDG: Examples

- Common examples
  - **Congestion** - engorged veins, especially upper lungs
  - **Emphysema** - diminished vessels
  - **Shunt vascularity** - all vessels enlarged
  - **Lymphangitic carcinoma** - irregular infiltration around vessels may resemble vessel enlargement

## Vascular Pattern DDG: Examples, cont.

- - **Arterial hypertension** - large central arteries with peripheral tapering
- - **Thromboembolism** - locally diminished vessels with possible vessel mass centrally located
- - **Bronchial circulation** - irregular vessels in unusual directions

## PAH vs. PVH

### **Pulmonary Arterial Hypertension**

enlarged central and hilar vessels  
pruned peripheral vessels  
mosaic perfusion  
cor pulmonale  
PA atherosclerosis

### **Pulmonary Venous Hypertension**

septal lines  
smooth pleural thickening  
pleural effusion  
ground glass opacity





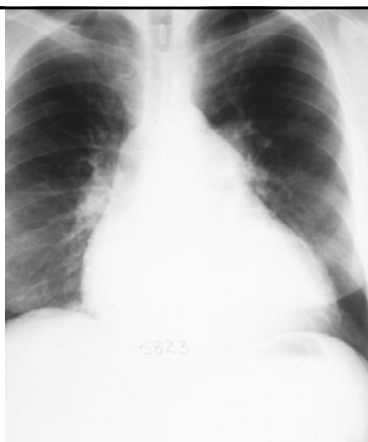

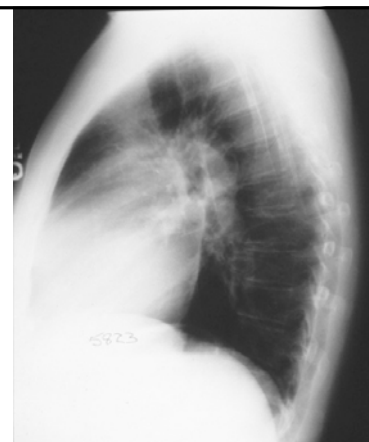

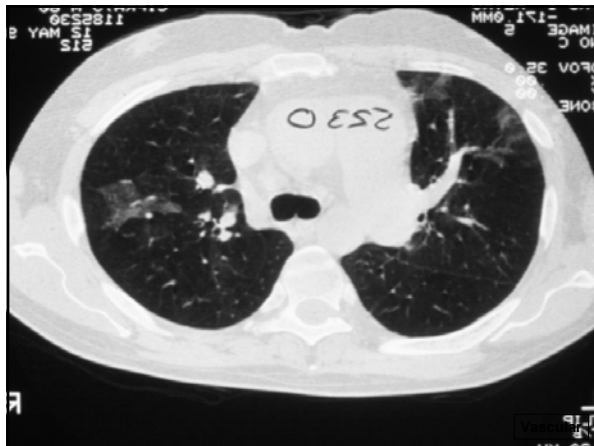

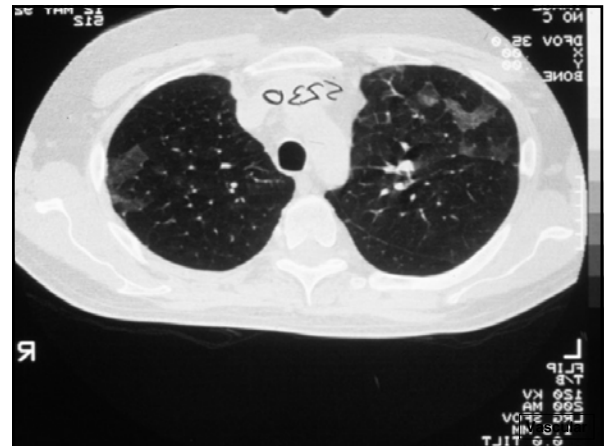

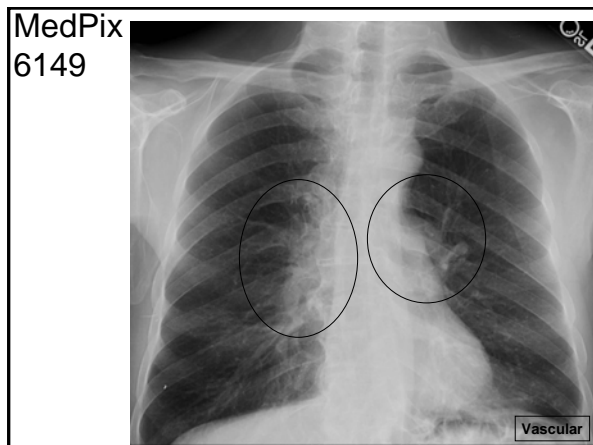

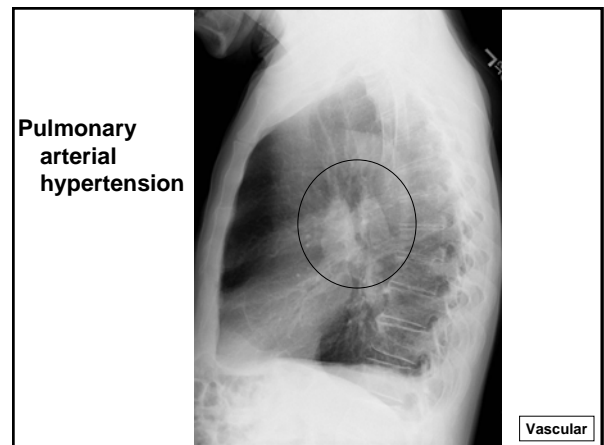

## AIRWAY (BRONCHIAL) PATTERNS

- Mechanism:
- Complete or partial obstruction of airways
- Thickening of airway walls
  - or displacement of vessels due to overaeration, COPD, etc.

Airway

## Airway (bronchial) Pattern; Forms

### Complete airway obstruction

- opacity and decreased volume

### Partial obstruction

- lucency and increased volume

### Wall thickening

- tram tracks, central cystic spaces or circles

Airway

## Airway (bronchial) Pattern DDG

- Opacities** - endobronchial malignancies, granulomas, inflammatory, benign or congenital masses, mucous plugs, foreign bodies
- Lucencies** - COPD, cysts, blebs, pneumatoceles
- Thickening** - bronchiectasis, chronic bronchitis

Airway

## Airway Patterns cont. Additional signs with CT

- Thick-walled airways, circular on end, often "signet rings"
- Cystic spaces centrally located
- Cystic spaces with very thin walls or no apparent walls
- Thin, stretched vessels
- Bronchiectasis

Airway

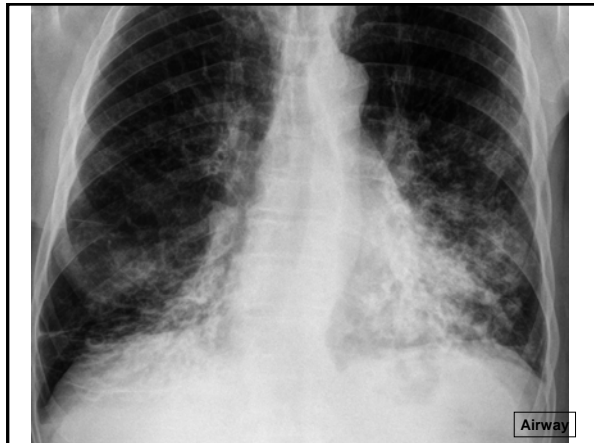

Airway

### • Bronchiectasis



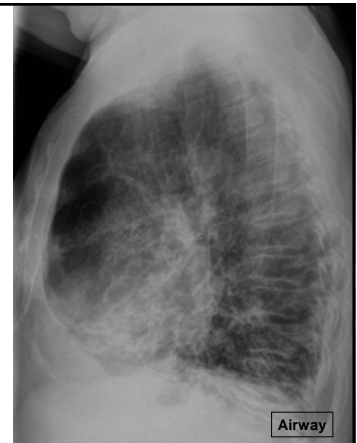

Airway

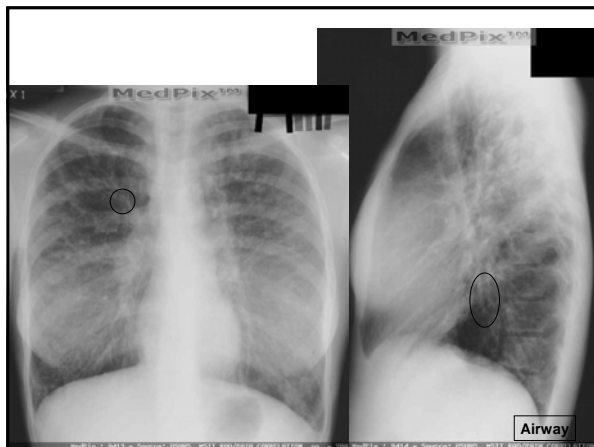

Airway

## MedPix 9413 Cystic Fibrosis

- The radiographic findings are largely secondary to the bronchial obstructions by the thick adherent secretions. Pulmonary hyperinflation is evidenced in this case by the narrow heart and mediastinum and the slightly depressed diaphragm.
- The hila are prominent and there is lobulated contour of the right hilum consistent with the presence of adenopathy which is common in these patients. The most prominent findings in this patient are the changes related to bronchiectasis.
- There is bronchial wall thickening seen as bronchial cuffing or "tram lines". Dilated bronchi are particularly well seen in the upper lungs where widened tubular and branching lucencies can be seen peripherally some of which containing tubular opacities representing impacted mucus.

Airway



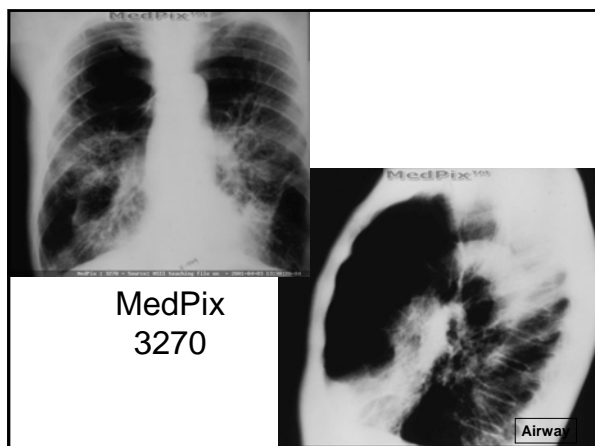

## COPD with bullous emphysema

### FINDINGS:

The lungs are hyperinflated and the diaphragms are markedly flattened, especially on the lateral view. There are numerous lucent "holes" in the lungs and the vessels are displaced and asymmetrical.

### PATTERN:

Air trapping is present, especially in multiple bullae with thin walls. These are the findings of bullous emphysema. Most such patients have COPD, the most common of all airway diseases.

### DIFFERENTIAL DIAGNOSIS:

A few emphysematous patients have normal airways, with abnormal elasticity of alveolar walls, such as in alpha one antitrypsin deficiency.

### DIAGNOSIS: COPD with bullous emphysema

- <http://rad.usuhs.mil/medpix/medpix.html?mode=single&recnum=1696&th=1> **Airway**

## Small Airway Disease cont.

### • Examples of bronchiolitis

-Infectious - e.g., Viral, mycoplasmal

-Allergic

-Toxic - e.g., chlorine, phosgene

-Idiopathic

**Airway**

## Summary

### Overview

Definitions  
Patterns  
DDG  
DDS  
Cases, examples



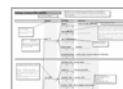

### CXR interpretive process

Clinical reasoning:

ID CD

Search pattern:

(ABCD'S)<sup>2</sup>

Systematic process: Volumes

Patterns location: DD

### Major CXR Patterns

**Mass**  
**Consolidative**  
**Interstitial**  
**Vascular**  
**Airway**

**Quiz:** available on-line

Questions:

Today, Friday and Monday

**Overview**