

## MSK Trauma: Imaging Essentials and Language of Fractures



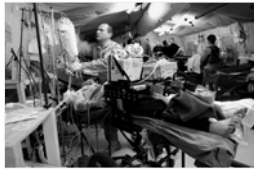

**Les Folio, DO, MPH**  
Col, USAF, MC, SFS  
lfolio@usuhs.mil

Assistant Professor, Radiology and Radiological Sciences  
MS-4 Radiology Clerkship Director  
Assistant Chair for Military Radiology  
Uniformed Services University of the Health Sciences

## Announcements

- MS 4 radiology elective specifics:
  - Plenty of availability in the classes (up to 20 ea)
    - Somewhat more crowded in first two blocks, however, rarely turn a student down
    - Sign up with Janice Merrick in Dept of radiology
    - Audience Response System, new comprehensive syllabus
    - One week clinical for solidifying the didactics
- Radiology Interest Group
  - Open to all students (radiology interest or other)
    - Had successful meeting weeks ago about residencies
  - More information contact RIG president:
    - Steven Craig at s8scraig@usuhs.mil

## Overview, Objectives

### Systematic Approach

Identify the abnormality (*Recognize* injury)  
Define the appearance (be descriptive)

Categorize (when able); patterns, grades  
Differential Diagnosis

### (ABCDE'S)<sup>2</sup> in MSK Imaging

#### Examples

Descriptive terms, considerations  
Adults, pediatrics  
SALTER



### Findings to recognize

\* = Things you (and your patient) don't want to miss  
Some are subtle, some invisible (only secondary signs)  
Some seemingly trivial trauma and findings can result in permanent disability



### Summary

#### Approach

\* = need to know to recognize

Mnemonics  
Overview  
Questions



References

Overview

## Recognize the Injury

**\* MUST**

Radiograph where it hurts or where it is deformed



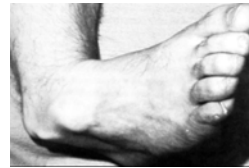

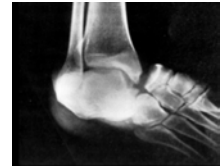

Overview

## \* Key Findings To Recognize

- Cases throughout that are used as example
- Need to recognize as intern, GMO, Flight doc
  - No time to look up, cannot afford to miss
  - Missing could end up with permanent deformity
- Must refer, at least until comfortable with dx, tx



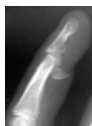

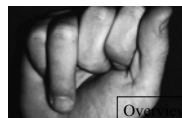

Overview

## Recognize the Injury: \* MUST

Two Orthogonal Views at a Minimum



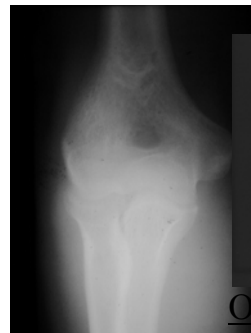

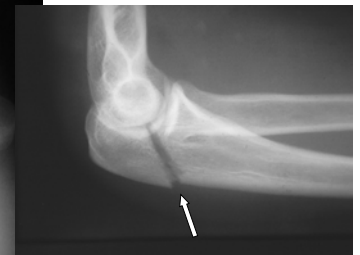

One View is NO View

Overview

## Recognize the Injury: \* MUST

Long Bones: Need to See the Joints at Both Ends



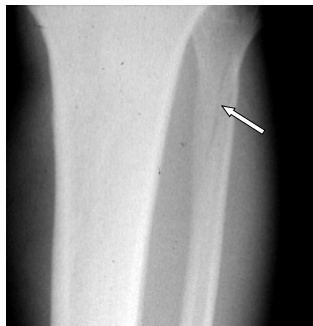

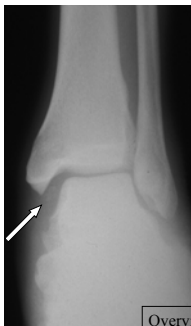

Overview

## Back to the Basics: Systematic Approach



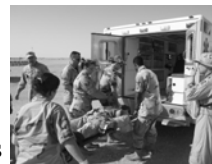

- CPR, ACLS, ATLS: ABCDE's
  - Airway, Breathing, Circulation
    - Disability (neuro, AVPU), Extremities
    - However, cervical spine stabilized before Airway
      - i.e. jaw-thrust in unconscious or suspected injury
  - Evaluate extremities after stabilizing ABC's
  - (ABCDE'S)<sup>2</sup> in MSK Imaging
- Radiologic triage: prioritize multiple cases

Approach

## \*(ABCDE'S)<sup>2</sup> in MSK Imaging

- |                                    |                                  |
|------------------------------------|----------------------------------|
| A = Anatomic appearance            | A = Alignment, Asymmetry         |
| B = Bone Density                   | B = Bone mineralization          |
| C = Cartilage (joint, disk spaces) | C = Contours, Characteristics    |
| D = Distribution                   | D = Deformity (trauma, acquired) |
| E = Erosions                       | E = Extent                       |
| S = Soft tissues                   | S = Swelling                     |



"Checklist"



MedPix Factoid 6900:  
<http://rad.usuhs.mil/medpix/medpix.html?mode=single&recnum=6900>

Approach

## "A" Anatomic Appearance



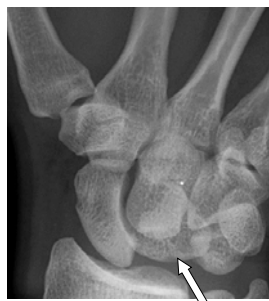

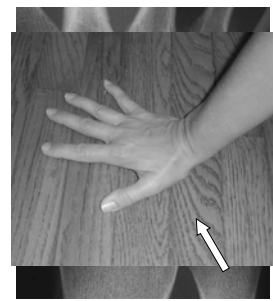

\*

(ABCDE'S)<sup>2</sup>

## "A" Anatomic Appearance



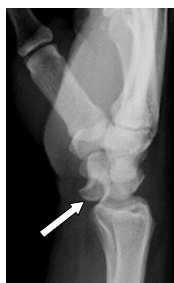

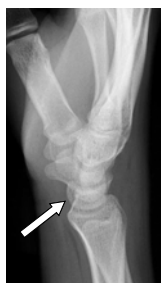

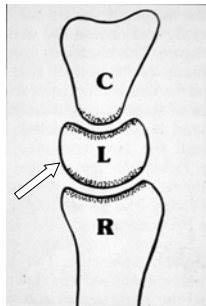

\*

(ABCDE'S)<sup>2</sup>



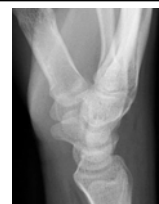

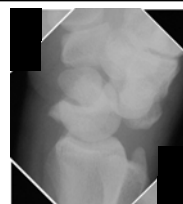

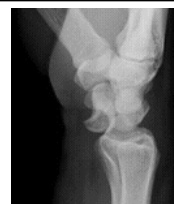

Normal

Perilunate Dislocation

Lunate Dislocation

\*

(ABCDE'S)<sup>2</sup>



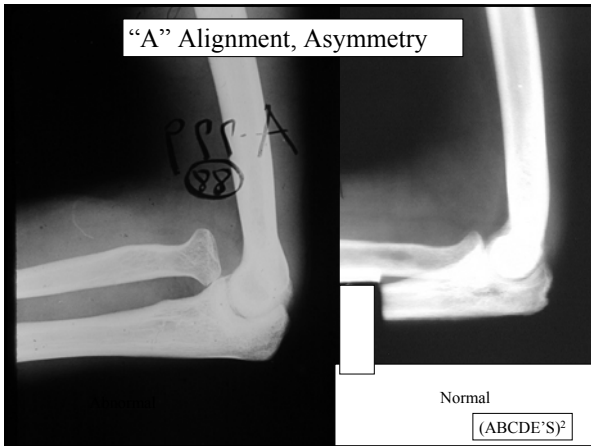

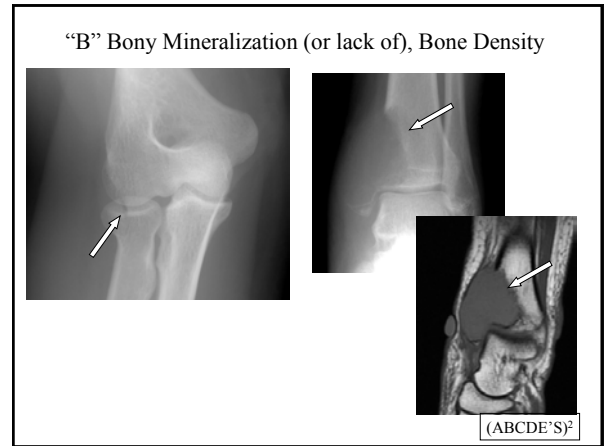

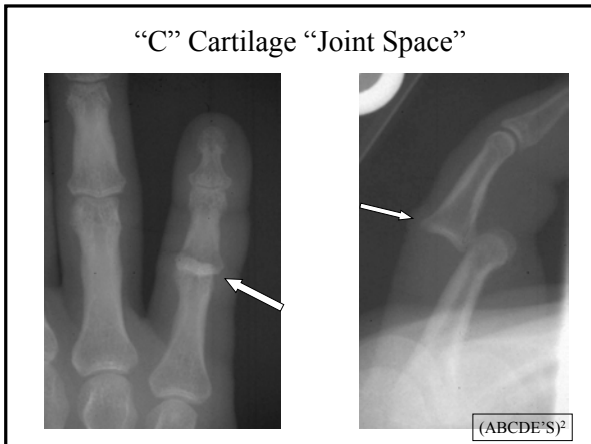

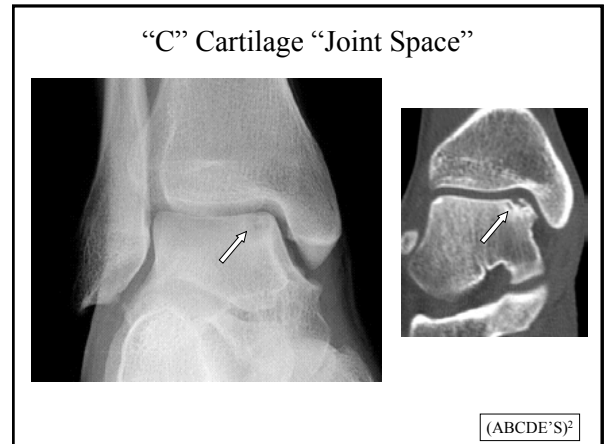

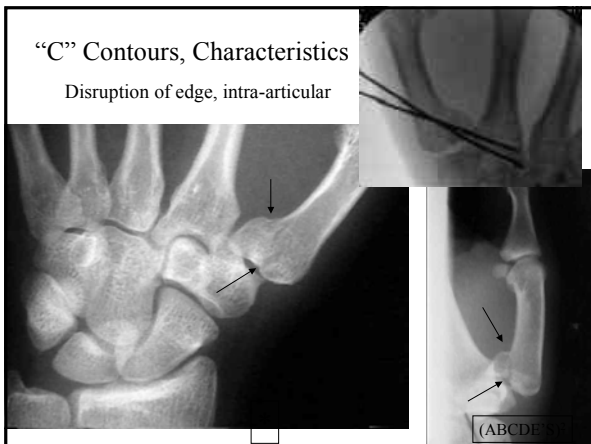

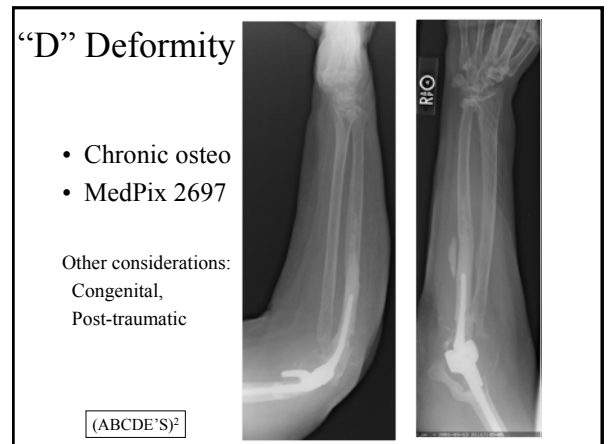

## Distribution

Multiple ribs with  
various stages of healing  
(Non-accidental trauma)

Other considerations  
Mets  
Metabolic



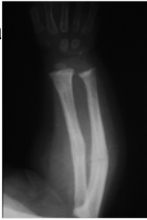

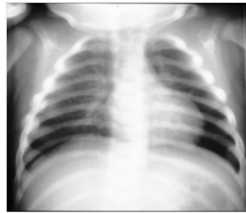

\*

(ABCDE'S)<sup>2</sup>

## "E" Erosions, Extent



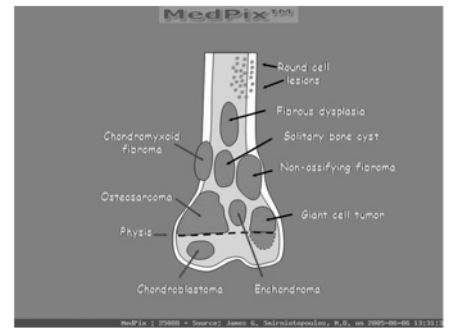

(ABCDE'S)<sup>2</sup>

## "E" Erosions, Extent



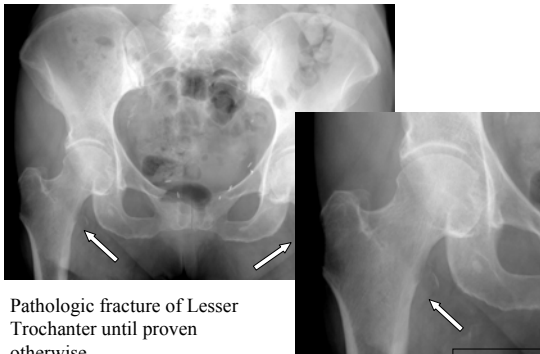

Pathologic fracture of Lesser  
Trochanter until proven  
otherwise

(ABCDE'S)<sup>2</sup>

## Lesser Trochanter



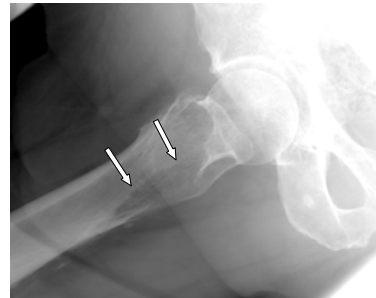

Large lytic lesion in intertrochanteric region  
of femur

(ABCDE'S)<sup>2</sup>

## Lesser Trochanter

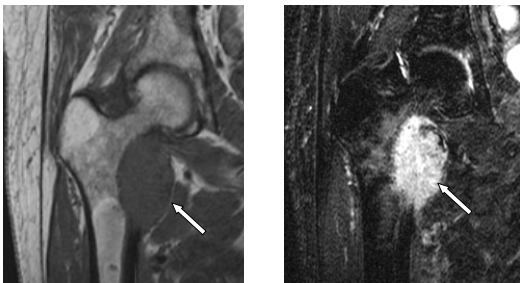

(ABCDE'S)<sup>2</sup>

## "S" Soft Tissues

Joint effusion  
= internal derangement

May get foreign bodies  
US may help dx and tx



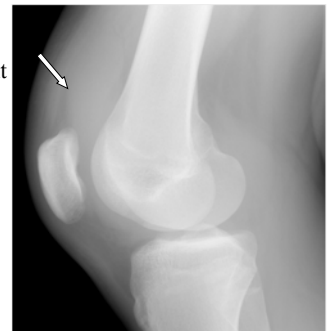

(ABCDE'S)<sup>2</sup>



## "S" Swelling, Soft Tissues



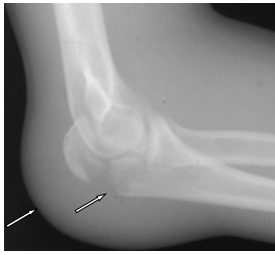

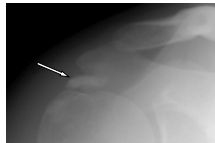

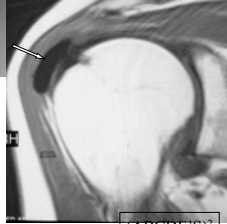

(ABCDE'S)

## Describing MSK Trauma

- |   |  |
|---|--|
| <ul style="list-style-type: none"> <li>• Integrity of Skin                     <ul style="list-style-type: none"> <li>– Open or Closed</li> </ul> </li> <li>• Severity of Fracture                     <ul style="list-style-type: none"> <li>– Incomplete/Complete</li> <li>– Comminuted</li> </ul> </li> <li>• Fracture Line                     <ul style="list-style-type: none"> <li>– Transverse, oblique, spiral</li> </ul> </li> <li>• Location</li> <li>• Avulsion, distraction</li> </ul> | <ul style="list-style-type: none"> <li>• Separation/Overlap of Fragments</li> <li>• Displacement                     <ul style="list-style-type: none"> <li>– Alignment/Position</li> </ul> </li> <li>• Relationship to Joint/Growth Plate</li> <li>• Integrity of Underlying Bone                     <ul style="list-style-type: none"> <li>– Pathologic fracture</li> </ul> </li> </ul> |
|---|--|

## Integrity of Skin

- Open
  - Surgical emergency – washout/debridement
  - Open fracture → open surgical reduction
  - Gas in soft tissues/bone thru skin
- Closed
  - Overlying skin intact
- Old terminology
  - Simple
  - Compound



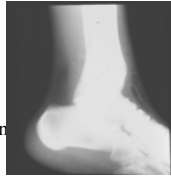

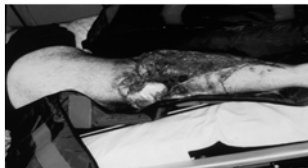

## Crush Injury to Distal Phalynx

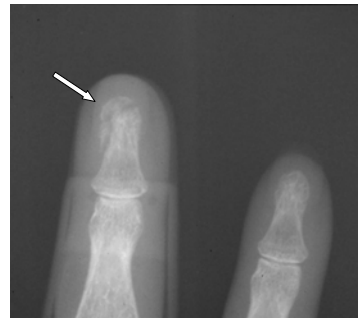

\*

Even if skin is intact, if the nail bed is not intact:  
consider it an open fracture: antibiotics

Open

## Penetrating Injuries: "Pencil-pusher"



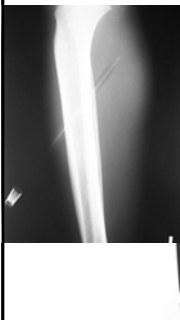

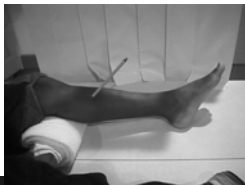

Open

## Blast, shrapnel, RPG



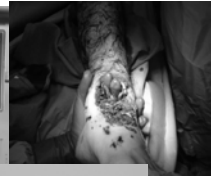

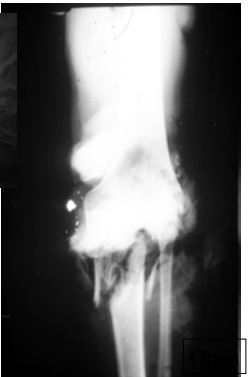

Open

## Blast Injury



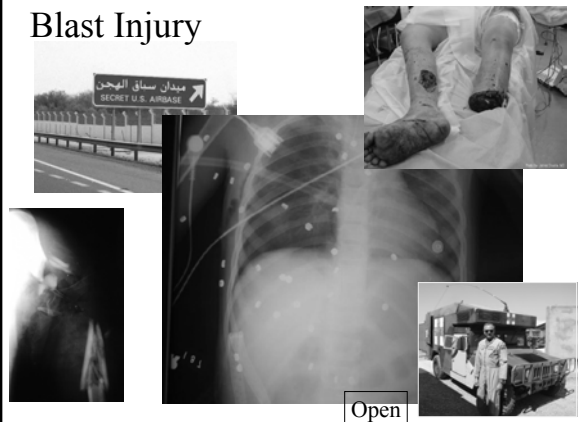

Open

## Vascular Considerations



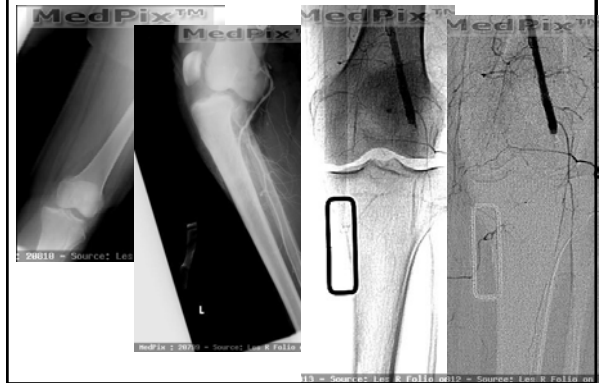

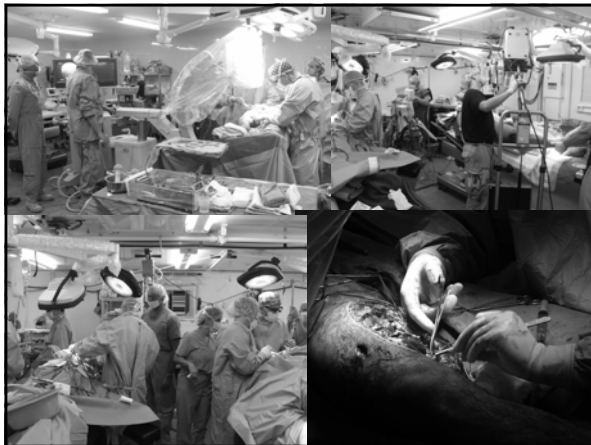

## Fractures

- A complete or incomplete break in the continuity of bone or cartilage



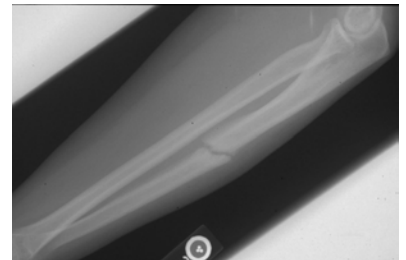

Fractures

## Severity of Fracture

- Complete – complete disruption of cortex
- Incomplete – only one side of cortex
  - Usually in children (Peds later in talk)
    - Greenstick – break on convex side
    - Torus – buckle
  - Adults:
    - Stress fx: abnormal stress to normal bone
    - Insufficiency: normal stress to abnormal bone

Fractures

## Complete Fracture

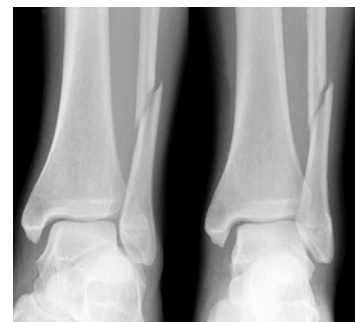

Fractures

## Stress Fracture

- Excess or abnormal stress applied to normal bone
- Resorption exceeds repair
- Bone scan or MR are more sensitive for detection of early stress fracture
- Insufficiency fracture
  - Normal stress to osteoporotic bone

Fractures



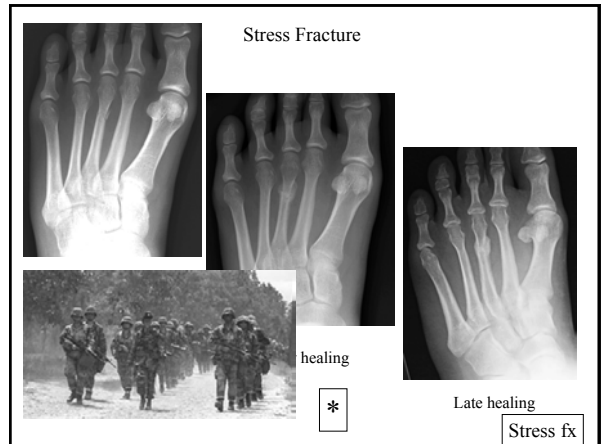

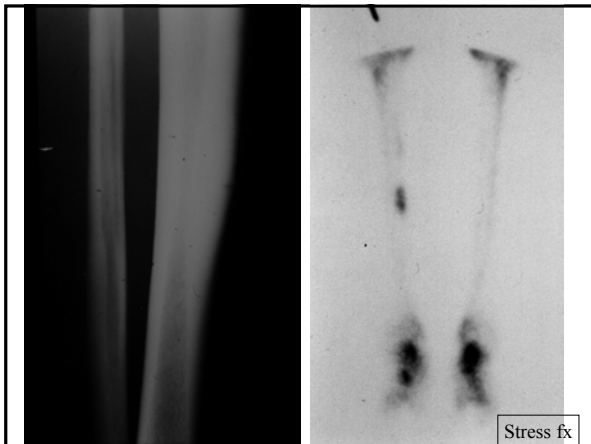

## Stress Fracture of Hip



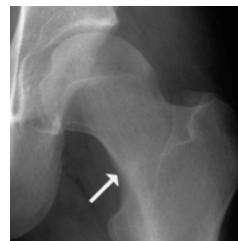

19 y.o. basic trainee presents with pain in left hip while running  
 -Plain film: demonstrates sclerotic line in femoral neck perpendicular to normal trabeculae

Stress fx

## Stress Fracture of Hip



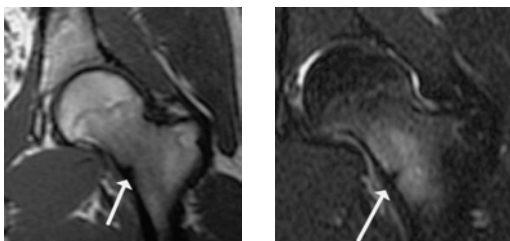

- MRI: demonstrates black line on all pulse sequences
- Line does not traverse entire width of femoral neck
- Surrounding edema is present

Stress fx

Incomplete fracture in adult is usually a stress fracture



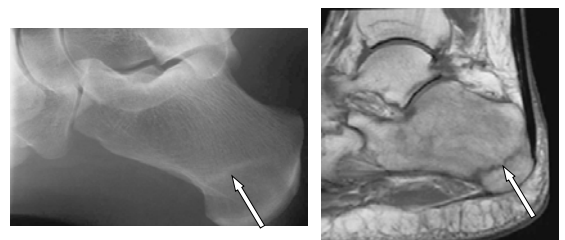

Stress fx



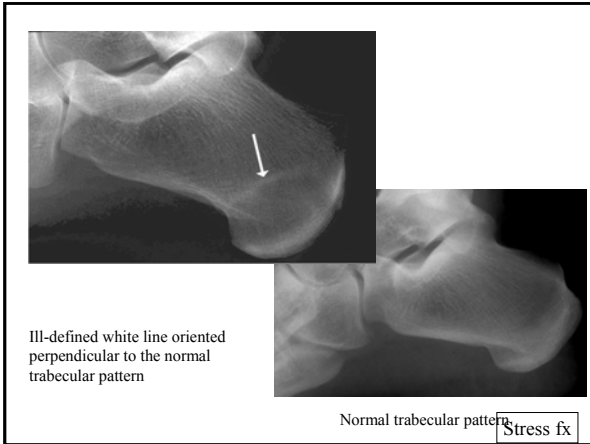

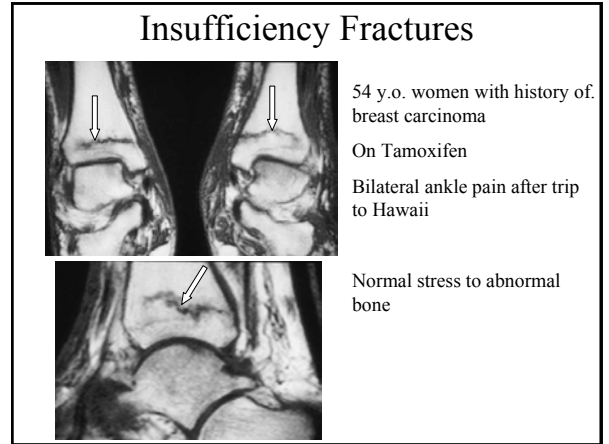

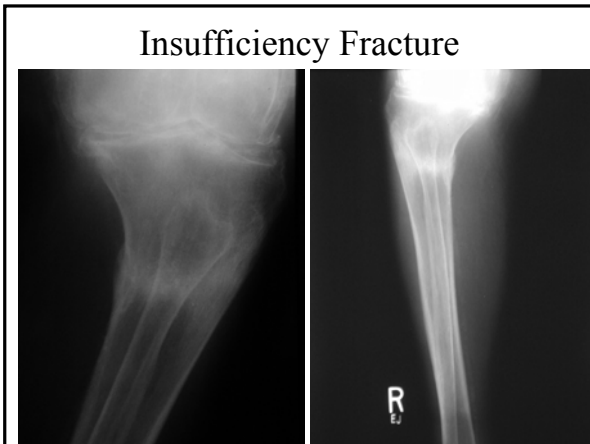

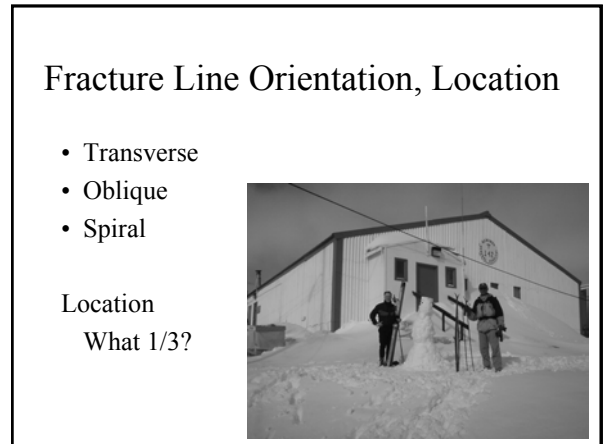

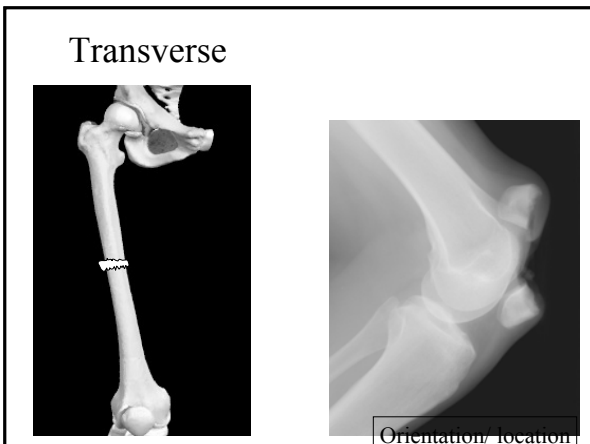

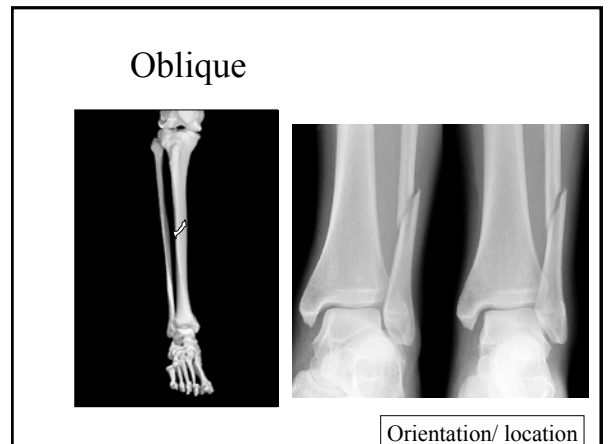

## Spiral



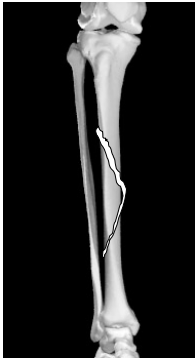

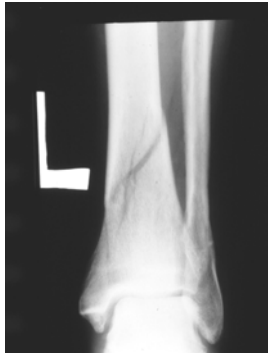

Orientation/ location

## Comminuted Fracture

- More than two fragments
  - Segmental
  - Butterfly



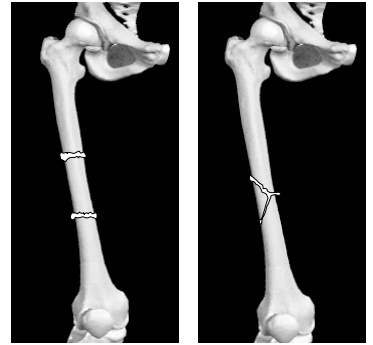

Orientation/ location

## Location

- Long bones: divide diaphysis into thirds



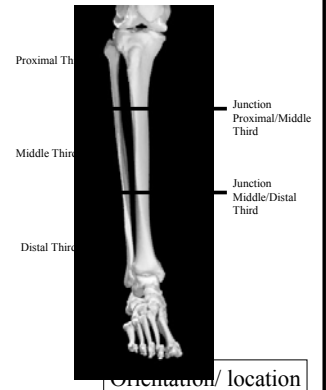

Orientation/ location

## Location: Specific Anatomic Description

- Humeral head
- Tibial plateau
- Waist of scaphoid
- Femoral condyle
- Femoral neck
- Intertrochanteric



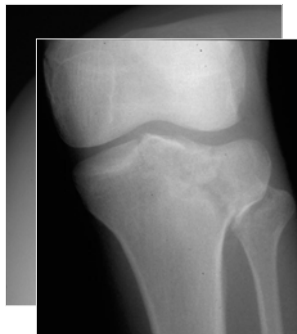

Orientation/ location

## Fibro-osseous Rings

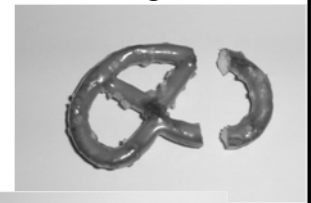

Simple or complex rings



## Osseous Rings

- Pelvis
- Mandible
- Radius/ulna
- Tibia/fibula
- Post elements spine, Atlas
- Orbit
- Maxillary Sinus



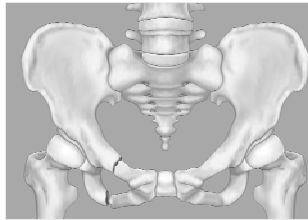

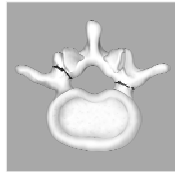

\*



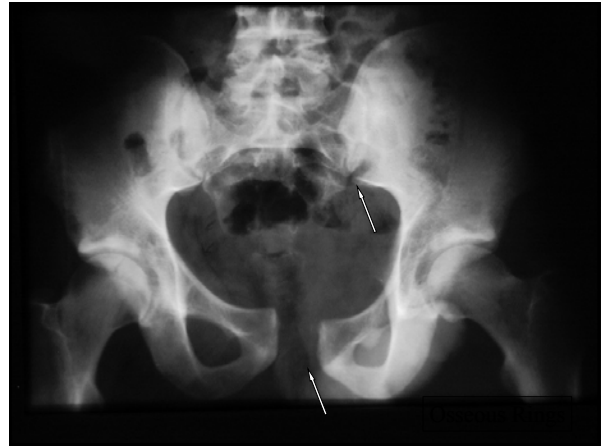

## Ulna/Radius, Tibia/Fibula

Act Like Ringed Structures

-If one bone  
fractured



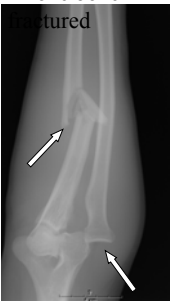

-Look for fracture or  
dislocation of other bone



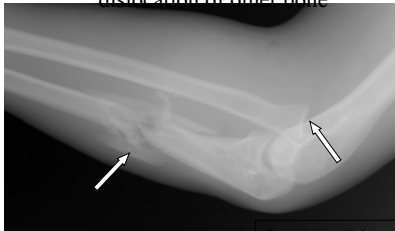

Osseous Rings

## Separation/Overlap of Fragments

- Distraction
  - Separation of fragments
    - Tendon
    - Traction
    - Interposed soft tissue



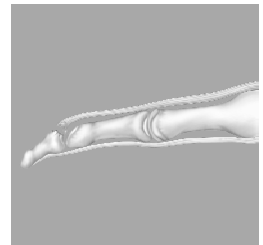

## Mallet Finger

Sudden resisted flexion of  
DIP joint

Finger jammed or distal  
tip hit with a ball

Can result in permanent  
Swan-Neck deformity  
especially if not properly  
diagnosed and/or treated



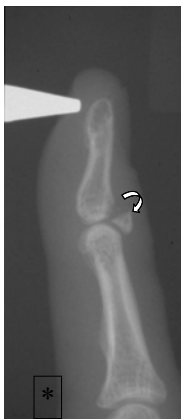

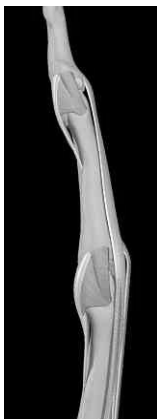

\*

Separation/Overlap

## Avulsion Fracture of Flexor Digitorum



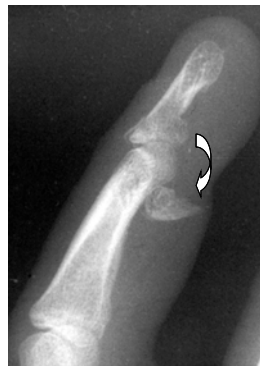

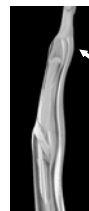

\*



Separation/Overlap

## Overriding Fragments

- Describe in cm
- Transverse fx of middle 1/3 of radius with 2 cm overlap on AP



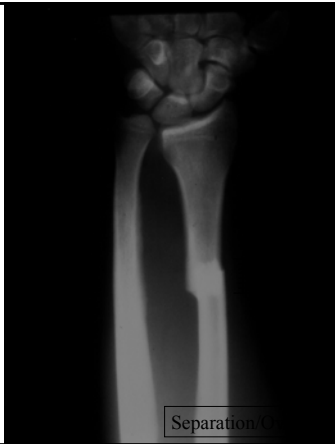

## Impaction

Fragments driven into each other

### Depression

Cortical meets cancellous

### Compression

Crushing of trabecular bone



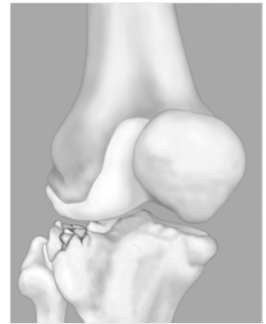

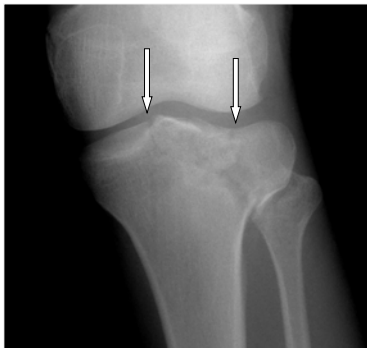

Impacted comminuted fracture of lateral tibial plateau with \_\_\_ mm of downward displacement

Separation/Overlap

## Position (Displacement)

- Description of fragments relative to normal
- Assume proximal fragment is normal
- Describe distal fragment relative to prox
  - Use shaft width as a guide
- Use terms anterior, posterior, medial or lateral

## Angulation

- Relation of long axes of one fragment to another
- Angulation is independent of displacement
- Assume proximal fragment is normal
- Describe direction of fracture apex
  - or
- Describe direction distal fragment

Position



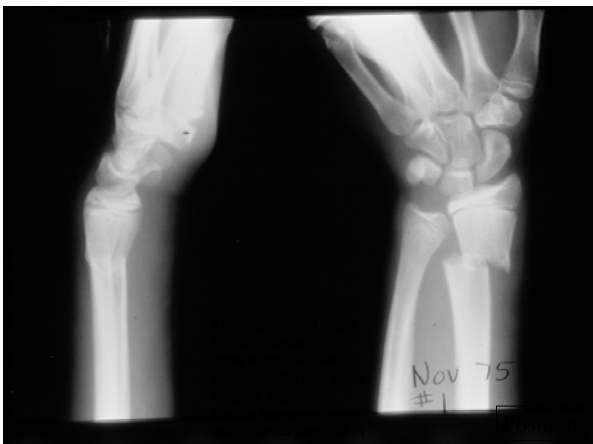

### Fracture Description

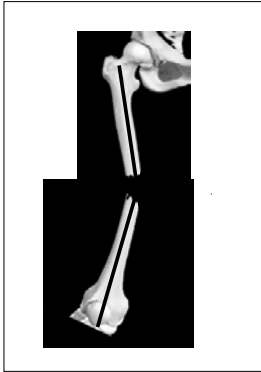

### Angulation

1. Assume proximal fragment is normal
2. Draw the axes of the two fragments

Position

### Fracture Description



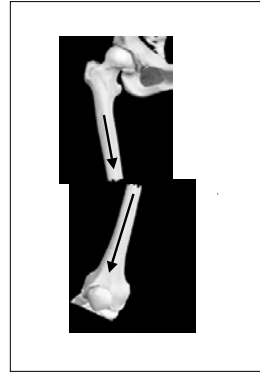

### Displacement

Quantify and give direction of displacement of distal fragment  
Use "shaft-width" to Quantify

- Distal fragment displaced 1 shaft-width medially
- Apex medial angulation

Position

### Fracture Description



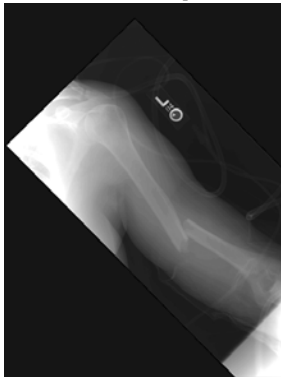

Distal fragment displaced 1 shaft-width laterally  
20° of apex medial angulation at fracture site  
1 cm of shortening (overlap) of fracture fragments

Position

## Pathologic Fracture

- Integrity of underlying bone is abnormal
- Diagnosis may be benign or malignant
- History is often minimal trauma
  - When fractured, either pathologic or insufficiency

## Pathologic Fracture

Expansile lucent area  
Large, metaphyseal  
Fallen fragment  
Narrow transition zone  
Simple bone cyst

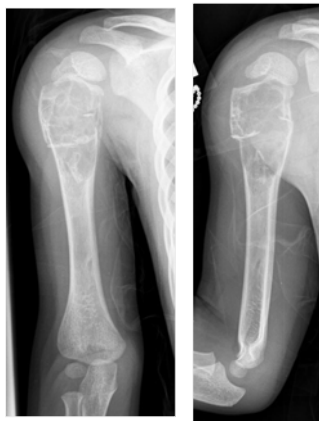

MedPix™

## Fracture Union Terminology

- Callus – new bone formed at fracture site
- Remodeling – reforming of callus along lines of stress to approximate normal contour
- Delayed Union – Fracture fails to heal in usual time but will heal if cause of delayed healing is corrected

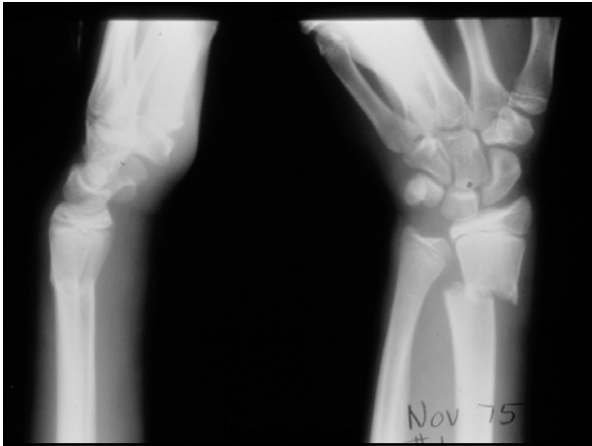

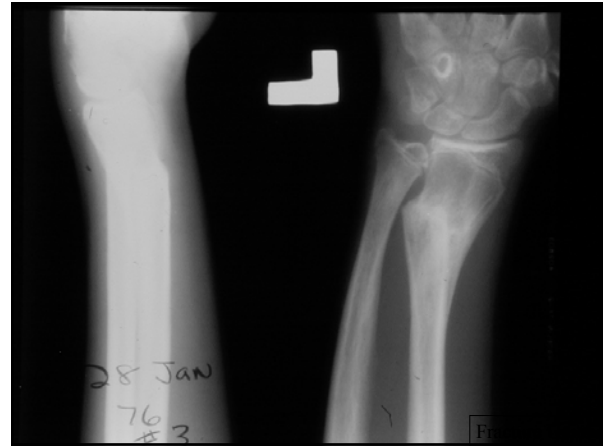

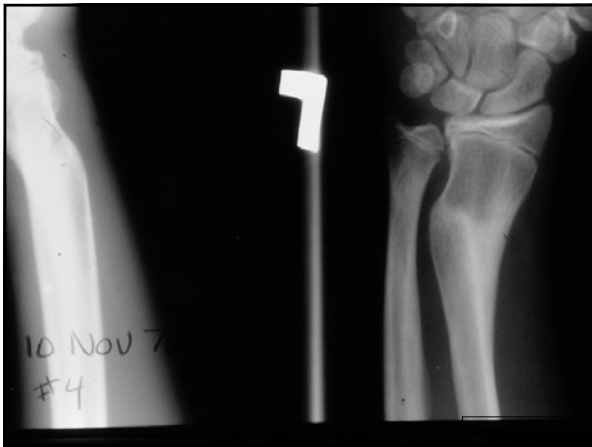

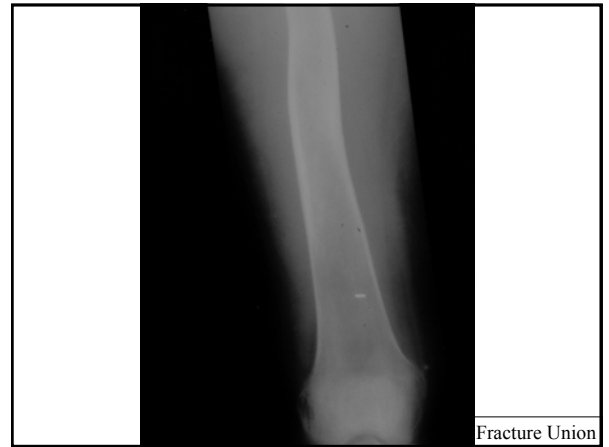

## More Fracture Union Terminology

- Non-union – failure of fracture fragments to unite and healing process has stopped
- Pseudoarthrosis – Bursal sac and fibrous tissue that develops at site of non-union
- Malunion – fracture fragments have healed with angular or rotational deformity that impairs function

Fracture Union



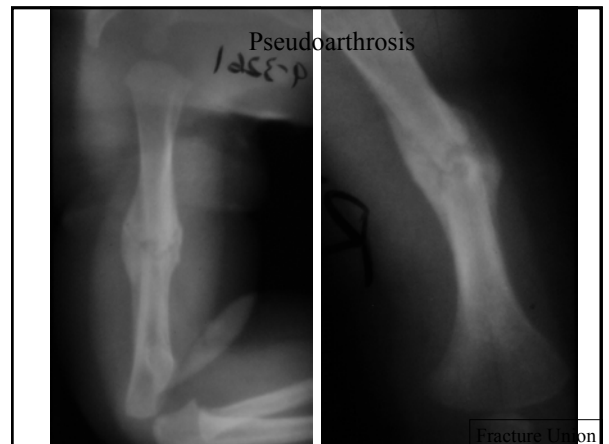

### Nonunion of Scaphoid Fracture



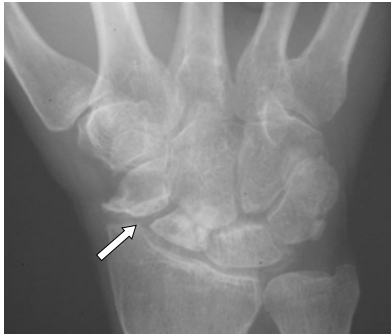

\*

Fracture Union

### Anatomic Snuff Box Tenderness



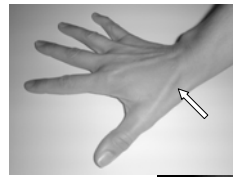

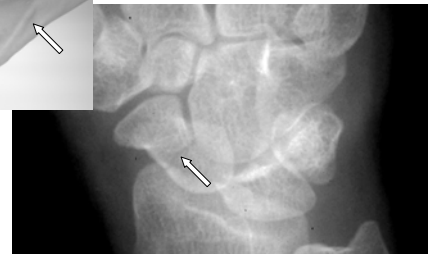

\*

Scaphoid Fracture

### Scaphoid View: Ulnar Deviation



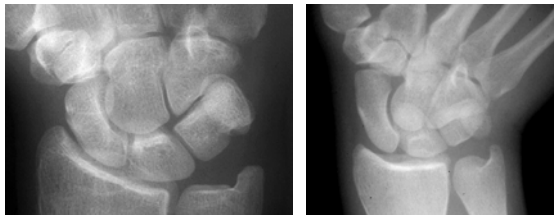

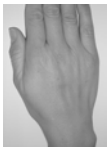

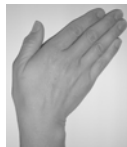

\*



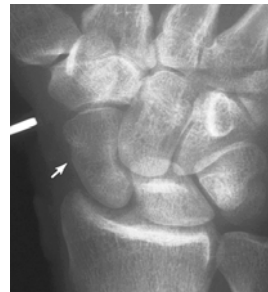

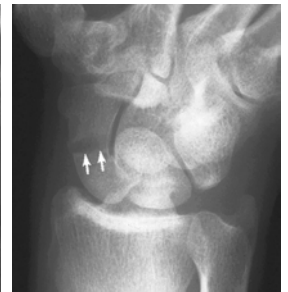

\*



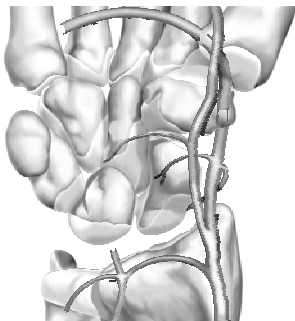

\*



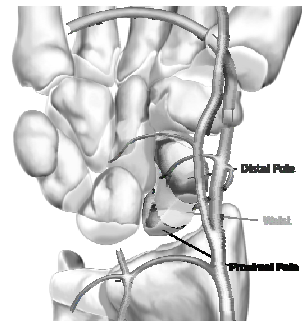

\*

## Avulsion Fracture

- Fracture involving the attachment site of a ligament or tendon insertion



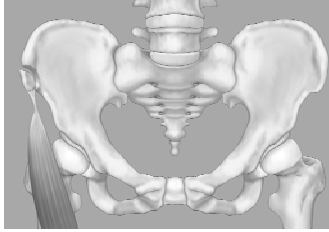

## Skier's Thumb Injury



Disrupt Ulnar Collateral Ligament



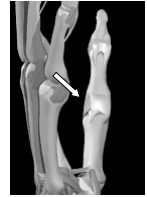

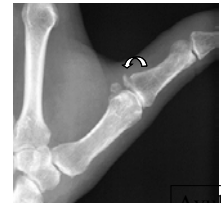

Avulsion

\*

## Anatomy: 1<sup>st</sup> Metacarpal Phalangeal Joint



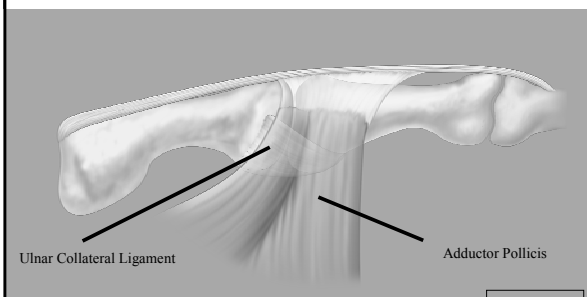

Avulsion

## Stener Lesion



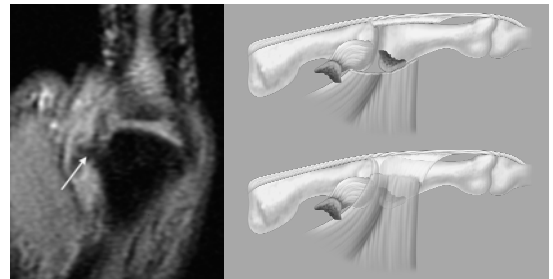

-UCL: retract and displaces superficial to the adductor aponeurosis

-Requires surgical repair: leads to instability and early arthrosis

Avulsion

## Volar Plate Avulsion

-Hyperextension injury



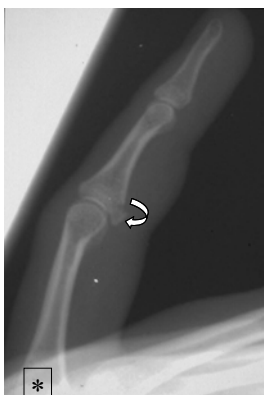

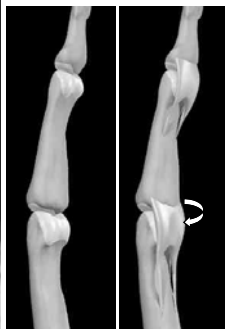

Avulsion

\*



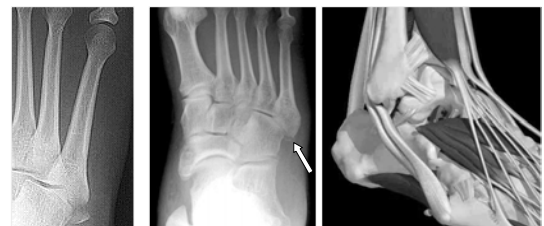

Avulsion of Peroneus Brevis Tendon

Jones fracture more distal

\*

## Apophyseal Avulsions

- Result from violent muscular contraction
- Typically seen in adolescent athletes
- Equivalent to a muscle pull in a mature athlete
- Sprinters, long jumpers, cheerleaders, hurdlers, gymnasts
- Pelvis: common location in adolescent runners

Avulsion

## Tendon attachment sites



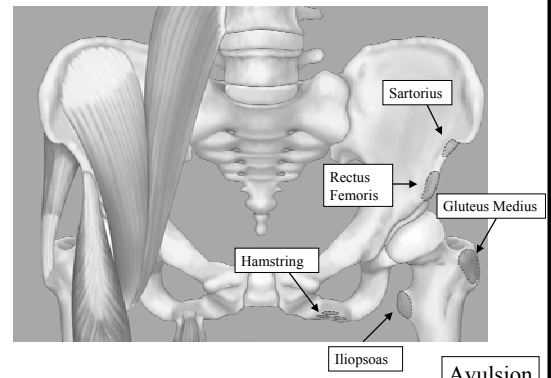

## Anterior Superior Iliac Spine



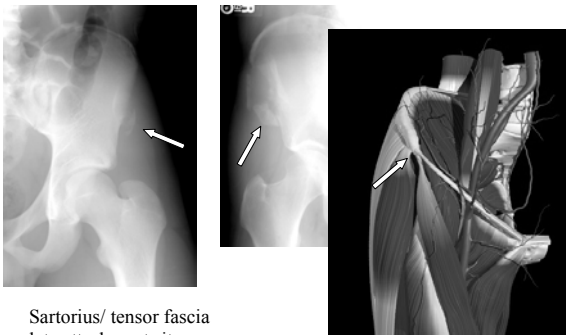

Avulsion

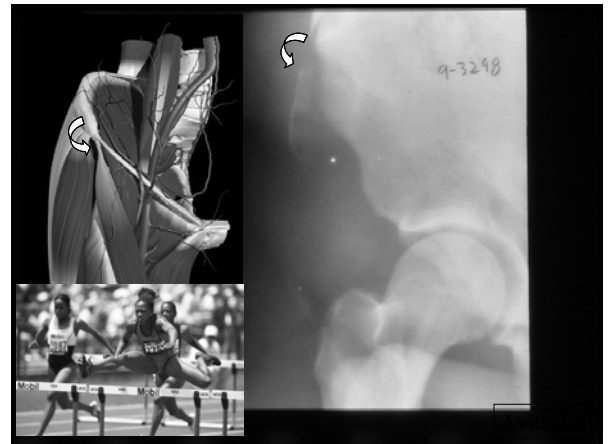

## Ischial Tuberosity: Hamstring/ Adductor Magnus Attachment Site



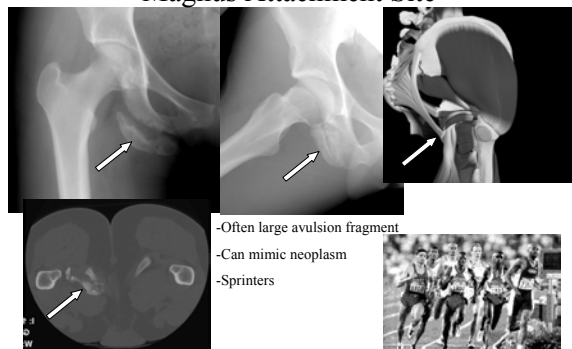

Avulsion

## Second Fracture: Lateral Capsule avulsion

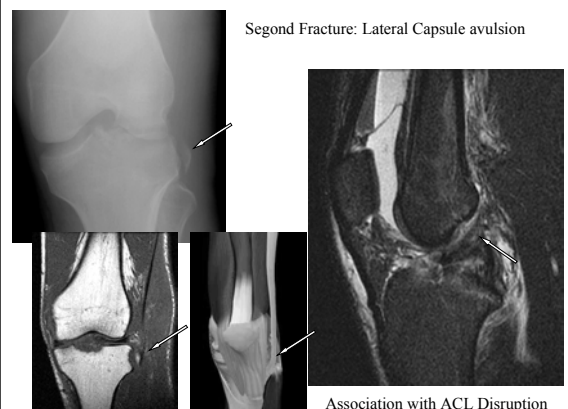

Association with ACL Disruption

Avulsion

## Intra-articular Fracture

- Fracture involves the joint surface of bone
- Often present with effusion
- Increased risk of post-traumatic osteoarthritis
- May involve bone and/or cartilage
- May require advanced imaging (CT or MR) to adequately characterize



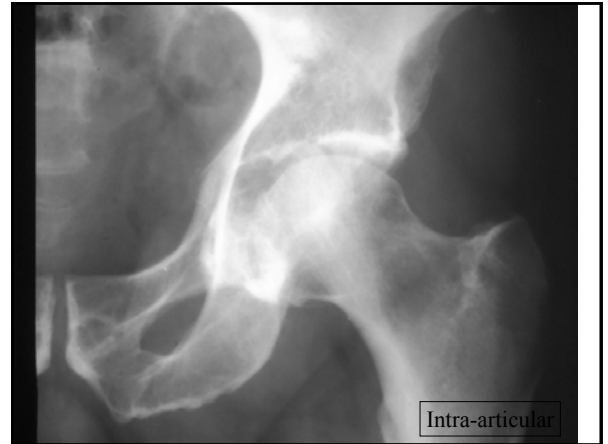

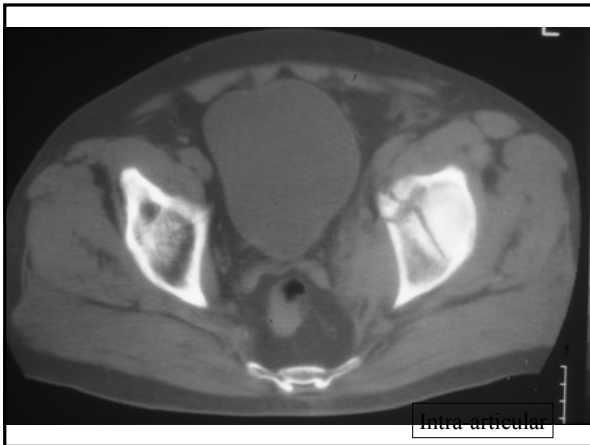

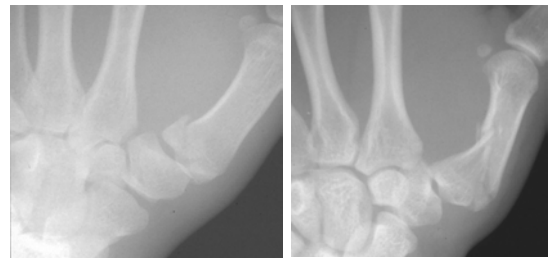

“Bennett”

“Rolando”

“Bad”

“Ruined”

\*

Intra-articular

## Subluxation



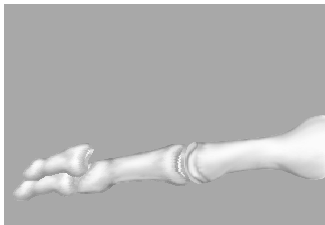

- Abnormal relationship between ends of a joint with some contact of the articular surfaces
- Incomplete dislocation



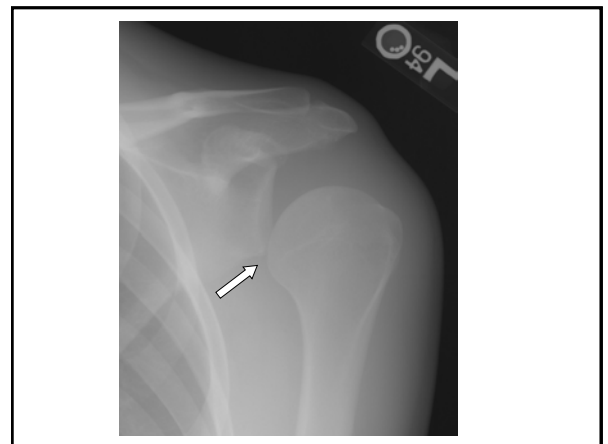

## Dislocation



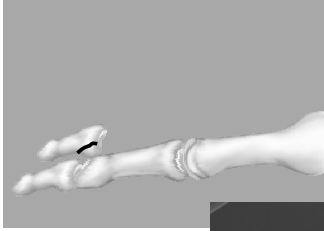

Complete separation of articular surfaces  
May be associated with a fracture  
-Fracture dislocation



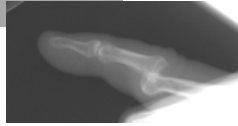

Dislocation



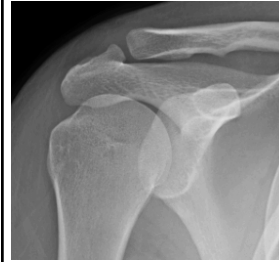

\*

Normal



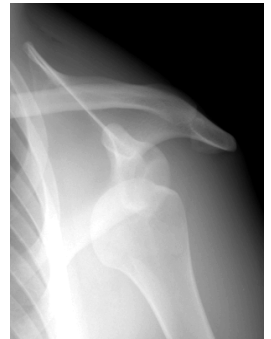

Anterior dislocation

## Anterior Dislocation (majority of shoulder)



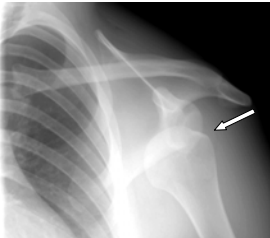

-Mechanism: fall on  
outstretched arm (or humerus)  
-X-ray: humeral head displaced  
anterior and medial

### Hill Sachs Lesion

-Occurs secondary to humeral head  
impaction against inferior glenoid  
rim



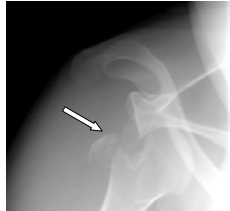

Dislocation:

Posterior more  
common in hip



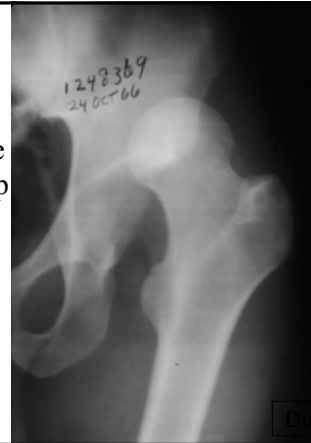

Dislocation

## Posterior Elbow Dislocation



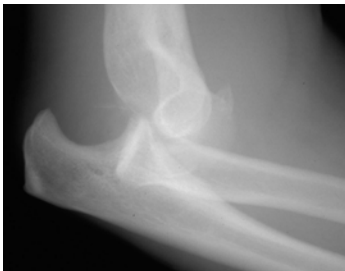

-Direction of dislocation determined by the position of the distal  
bones

Dislocation



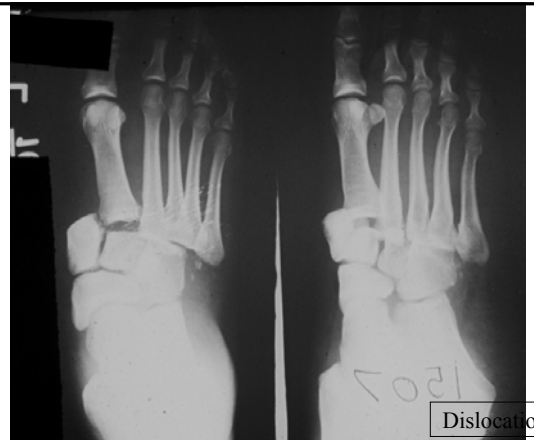

Dislocation

### Normal Anatomy of the Lisfranc Joint

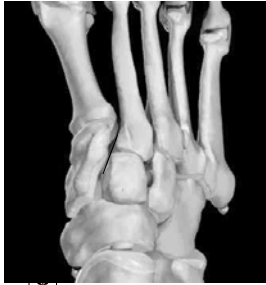

\*

Alignment



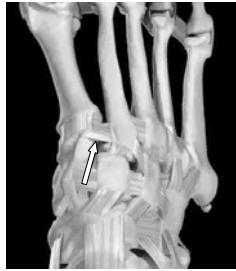

Lisfranc Ligament



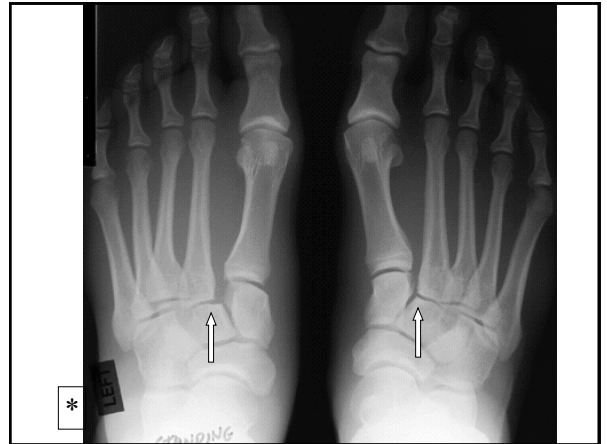

\*

## Diastasis

- Disruption of fibrocartilaginous joint
  - Pubic symphysis
  - Sacroiliac joint
  - Tibiofibular syndesmosis
  - Acromioclavicular joint



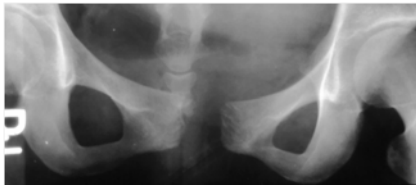

### Acromio-clavicular Joint Injuries

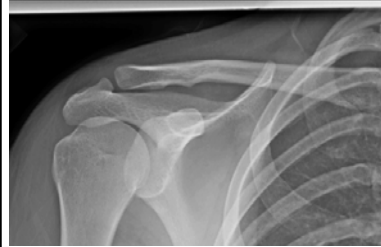

-Mechanism: fall on outer prominence of shoulder

-Grade I injury- mild strain of AC joint

Diastasis

### Acromio-clavicular Joint Injuries



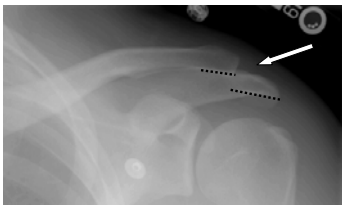

-Grade II injury- moderate strain

\*

Diastasis

### Acromio-clavicular Joint Injuries



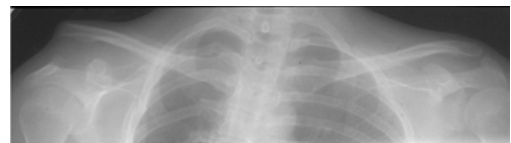

Grade III injury- severe



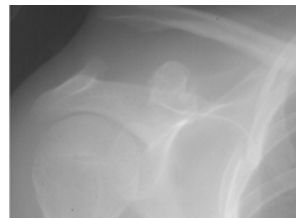

\*

Diastasis

Distal Tib-Fib Joint

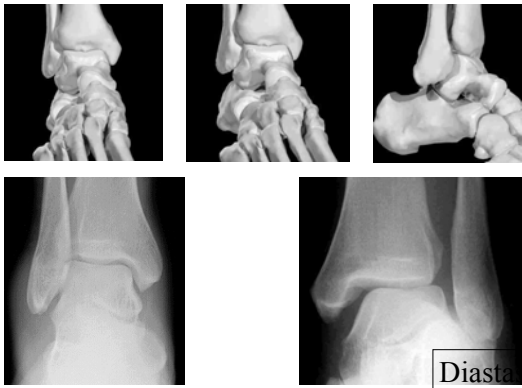

Diastasis

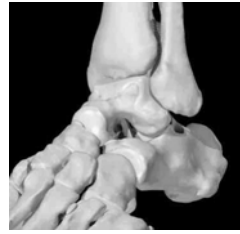

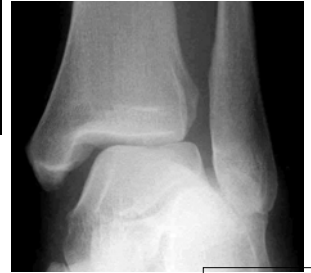

Diastasis

Lover's Heel



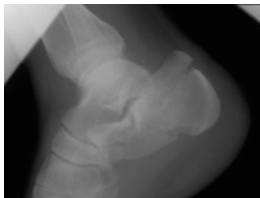

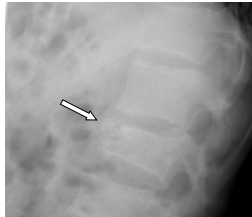

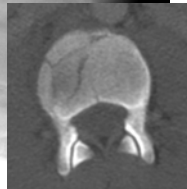

Dashboard Injury



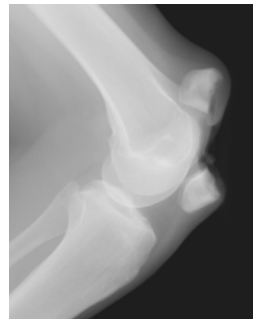

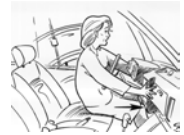

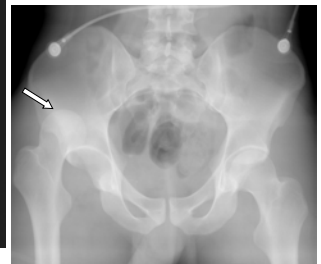

## Pediatric Injuries

- Injuries occur in different pattern in growing bone
  - Greenstick, torus, plastic fractures
- Injury to physal plate
  - Growth arrest and limb length discrepancy
- Injuries tend to heal faster

Greenstick



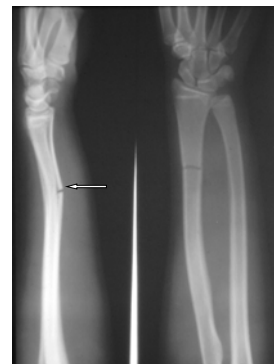

-Bowing with fracture on convex side

\*



## Torus "Buckle" Fracture



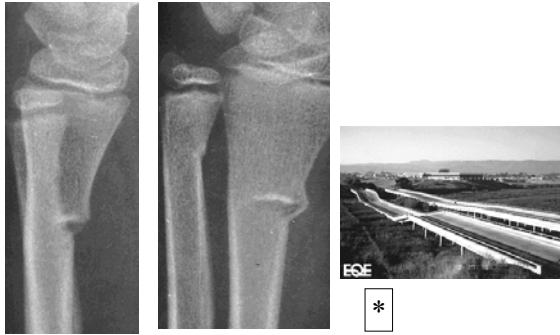

## Salter-Harris classification Mnemonic: usual orientation

- I. S = Separation: Physis (growth plate)
- II. A = Above epiphysis
- III. L = Lower fragment: Physis/Epiphysis
- IV. T = Through both
- V. E = Epiphysis: Crushed Physis.
- VI. R = Really bad (rare, perichondral)

<http://rad.usuhs.mil/modpix/modpix.html?mode=single&recnum=4191&table=cards&search=salter%20harris&search=salter%20harris#top>



## Salter Harris Fracture Classification



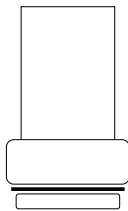

- I – Through physeal plate  
–May need comparison views to recognize  
"Separation"

SALTER

## Salter Harris Fracture Classification



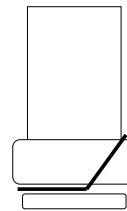

- II – Physeal plate + metaphysis  
–Most common  
–"Above"

SALTER

## Salter Harris Fracture Classification



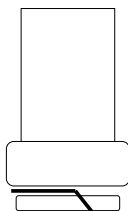

- III – Physeal plate + epiphysis  
"Lower"

SALTER

## Salter Harris Fracture Classification



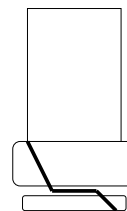

- IV – Metaphysis, physeal plate, epiphysis  
"Through both"

SALTER

## Salter Harris Fracture Classification



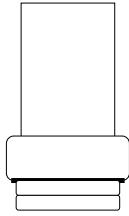

V – Crush injury of physal plate  
“Epiphysis”

SALTER

Salter IV

(T = Through both)



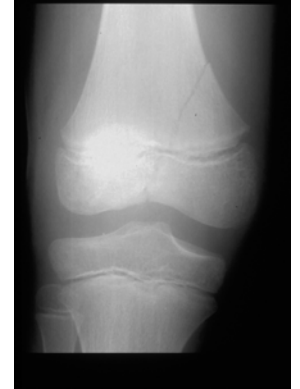

\*

## Nonaccidental Trauma

- Must consider child abuse with unexplained injuries
- Specific injury patterns
  - Transverse fracture through long bone
  - Metaphyseal corner fractures
  - Metacarpal/metatarsal fractures
  - Posterior/anterolateral rib fractures
  - Multiple fractures in various stages of healing

\*



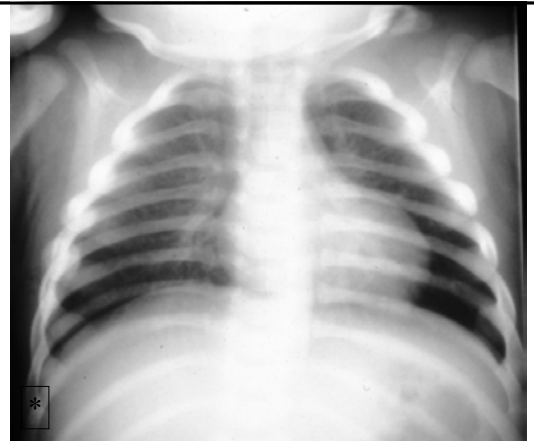

\*



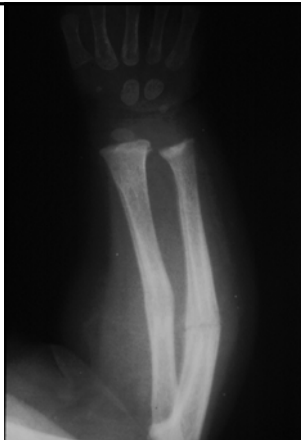

\*

## Summary

SALTER

(ABCDE'S)<sup>2</sup> in MSK Imaging

A = Anatomic appearance	A = Alignment, Asymmetry
B = Bone Density	B = Bone mineralization
C = Cartilage (joint, disk spaces)	C = Contours, Characteristics
D = Distribution	D = Deformity (trauma, acquired)
E = Erosions	E = Extent
S = Soft tissues	S = Swelling

ID CD

I dentify the abnormality (*Recognize* injury)  
D efine the appearance (be descriptive)

C ategorize (when able); patterns, grades  
D ifferential Diagnosis

