

Common Adult Brain Tumors

James G. Smirniotopoulos, M.D.
Radiology and Radiological Sciences
Uniformed Services University
of the Health Sciences
Bethesda, MD
jsmirnio@rad.usuhs.mil

Educational Objectives

- Distinguish Intraaxial from Extraaxial
- Circumscribed vs. Diffuse Astrocytoma
- Grades of Diffuse Astrocytoma
- Natural Hx of Astrocytoma
- Limitations of Surgery for Diffuse Astro
- Primary CNS Lymphoma

Brain Neoplasia: Frequency*



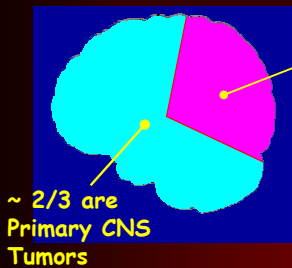

~ 1/3 are
Metastatic
CNS Tumors

~ 2/3 are
Primary CNS
Tumors

Levin VA et al.
Cancer: Principles & Practice of Oncology.
1997: 2022 - 2082.

Primary CNS Neoplasms

- Primary
 - Intraaxial
 - Astrocytoma (Glioma)
 - Circumscribed
 - Diffuse
 - Lymphoma
 - Neuronal
 - Extraaxial
 - Meningioma
 - Schwannoma
 - Pituitary

Lesion Location

Where is the lesion ?

- Intraaxial
- Extraaxial



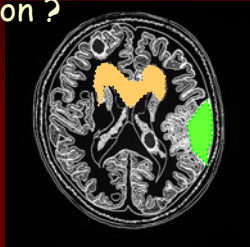

WHO Classification of Tumors

Tumors of neuroepithelium

Astrocytomas

- Oligodendrogliomas
- Mixed gliomas
- Ependymomas
- Glial tumors- uncertain origin
- Neuronal tumors & mixed neuronal glial tumors
- Embryonal tumors

} Gliomas

Lymphomas & hematopoietic tumors

Metastases

Primary CNS Neoplasms

- Primary
 - Intraaxial
 - Astrocytoma (Glioma)
 - Circumscribed
 - Diffuse
 - Lymphoma
 - Neuronal
 - Extraaxial
 - Meningioma
 - Schwannoma
 - Pituitary

Circumscribed Astrocytoma



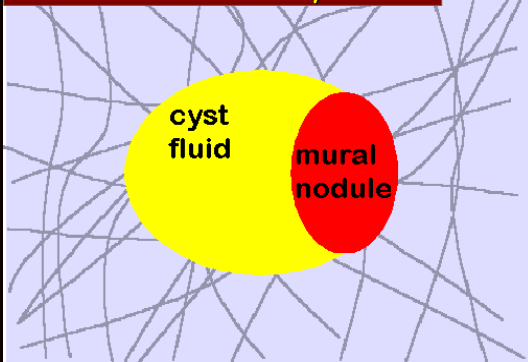

Pilocytic Astrocytoma



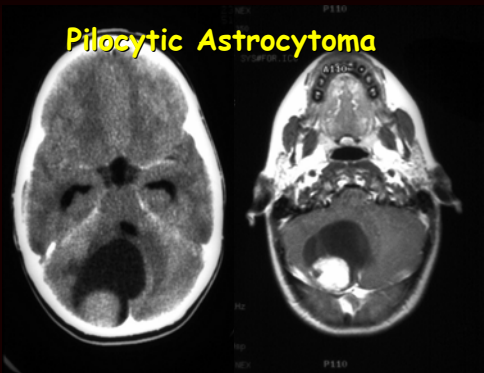

Pilocytic Astrocytoma



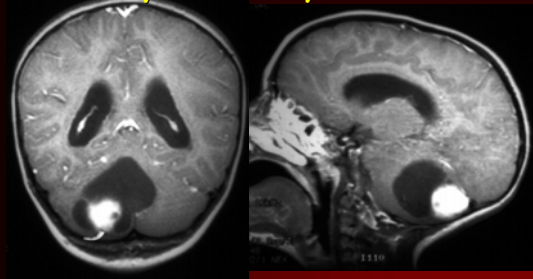

PILOCYTIC ASTROCYTOMA

Radiology

- Cerebellum, Diencephalon
 - rare in BS or Cerebrum
- Majority have significant "cyst"
 - "Cyst and Mural Nodule"
 - part of lining does NOT enhance
 - Nodule may be heterogeneous
 - Exceptional purely solid
- Nodule NOT hyperdense
- Calcification in 5-25%

PATHOLOGY

- Biphasic pattern
 - dense pilocytic glia
 - Rosenthal fibers
 - loose microcystic areas
- No necrosis
- Low grade
- Abnormal capillaries
 - allow enhancement
 - fluid production



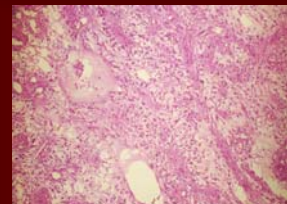

Primary CNS Neoplasms

- Primary
 - Intraaxial
 - Astrocytoma (Glioma)
 - Circumscribed
 - Diffuse
 - Lymphoma
 - Neuronal
 - Extraaxial
 - Meningioma
 - Schwannoma
 - Pituitary

Diffuse Astrocytoma



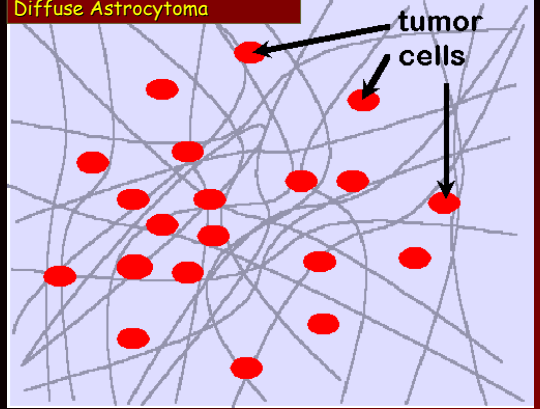

Astrocyte Mutation

- Normal Astrocyte
- Neoplastic
- Anaplastic
- GBM



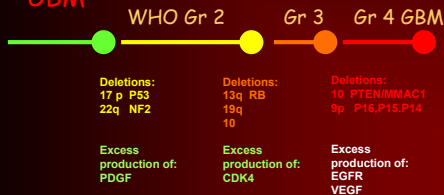

Diffuse Astrocytoma: Enlarged Hemisphere



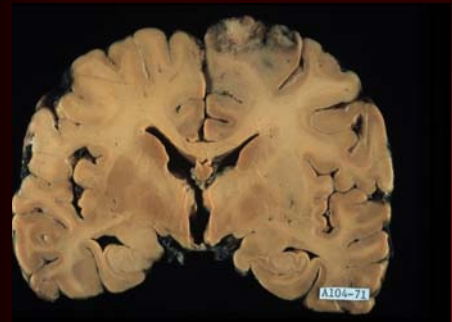

Diffuse Astrocytoma

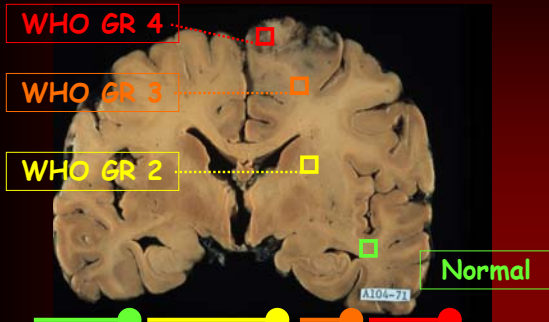

Astrocytoma WHO Gr 2

- Increased brain volume
 - Cellularity of white matter
- NO Neovascularity
 - Not allowed by WHO grading
 - Intact normal vessels
 - No enhancement
 - No vasogenic edema
- Homogeneous
 - Microcystic change

Gliomatosis Cerebri

Radiology - <http://rad.usuhs.mil>



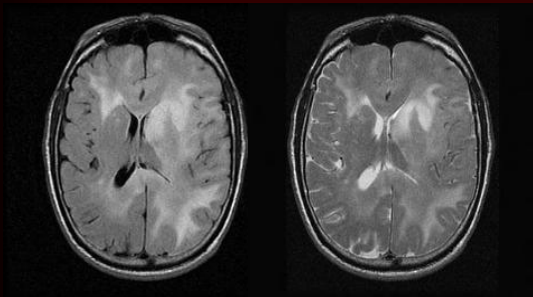

White Matter Tracts

Radiology - <http://rad.usuhs.mil>



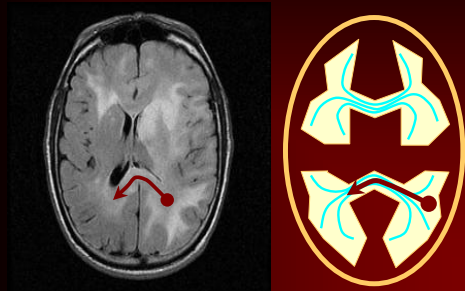

Gliomatosis Cerebri

Radiology - <http://rad.usuhs.mil>



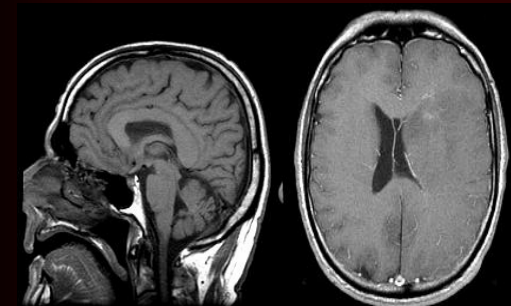

"Gliomatosis Cerebri" = Diffuse Astrocytoma

Radiology - <http://rad.usuhs.mil>



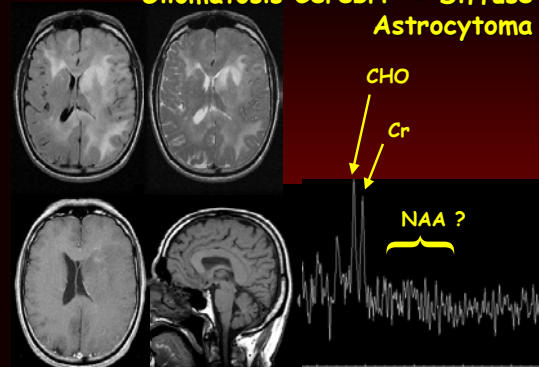

Brainstem Astrocytoma

Radiology - <http://rad.usuhs.mil>

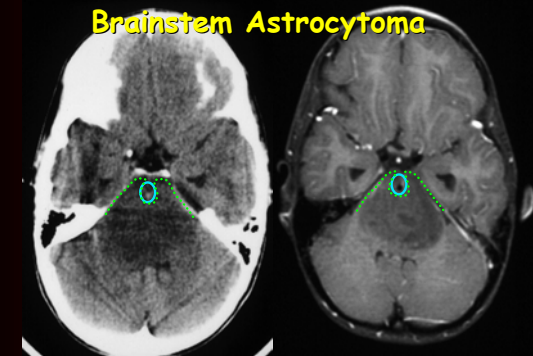

Brainstem Astrocytoma

Radiology - <http://rad.usuhs.mil>



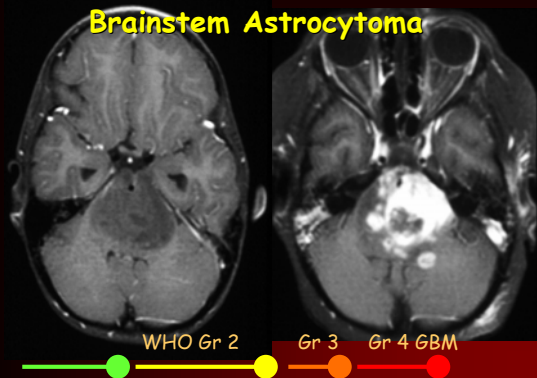

Diffuse Astrocytoma



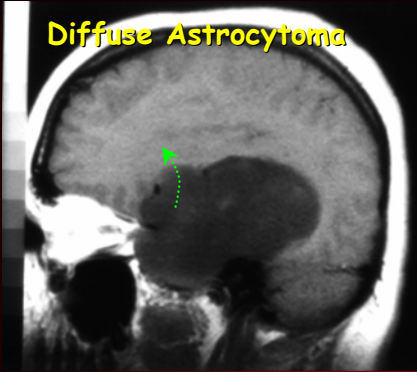

Diffuse Astrocytoma



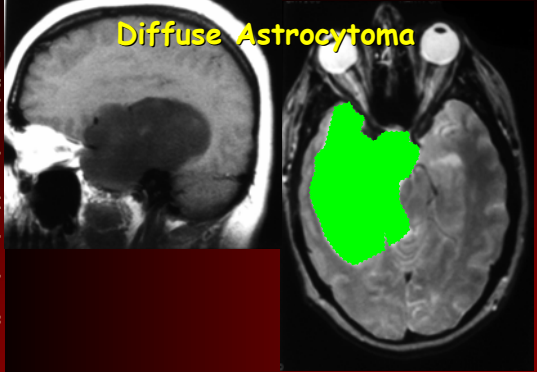

Astrocytoma: Microcystic change



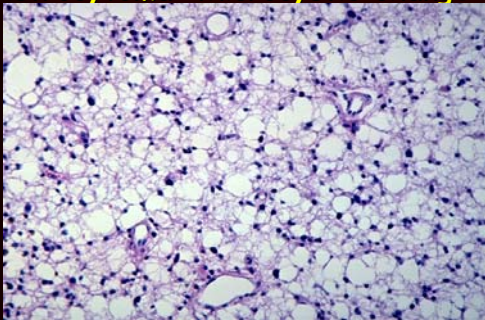

Primary CNS Neoplasms

- Primary
 - Intraaxial
 - Astrocytoma (Glioma)
 - Circumscribed
 - Diffuse
 - Lymphoma
 - Neuronal
 - Extraaxial
 - Meningioma
 - Schwannoma
 - Pituitary

Astrocytoma WHO Gr 4

- Glioblastoma multiforme
- Aggressive hypervascular mass
 - Abnormal arteries and veins
 - "Glomeruloid" capillaries
 - Incr. rCBV, rCBF, short MTT
 - Absent BBB
- Heterogeneous
 - Necrosis, vascular rim with tumor
 - Surrounding edema and tumor
- Deceptive lesion
 - Looks focal ... but is diffusely infiltrating

Glioblastoma Multiforme

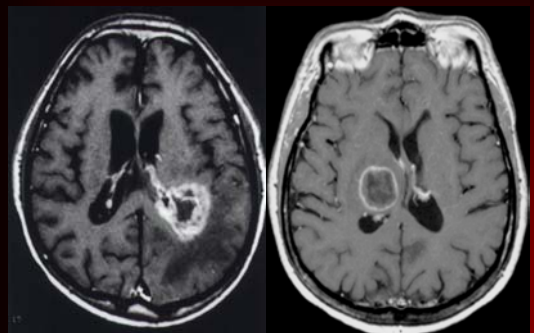

Glioblastoma Multiforme

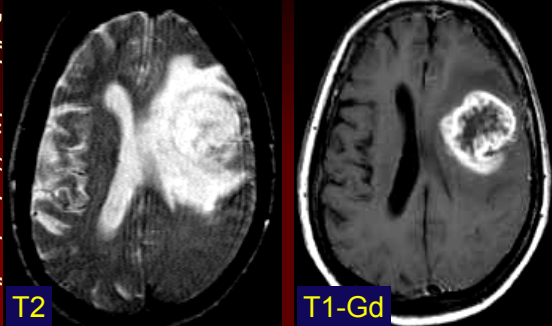

Diffuse Astrocytoma Spread

- We all see the enhancing hypercellular and hypervascular RIM
- Microscopically, cells spread through the white matter
- Corona of vasogenic edema has tumor
- But, tumor may extend beyond area of T2 abnormality
- MRS, DTI, Anisotropy may help



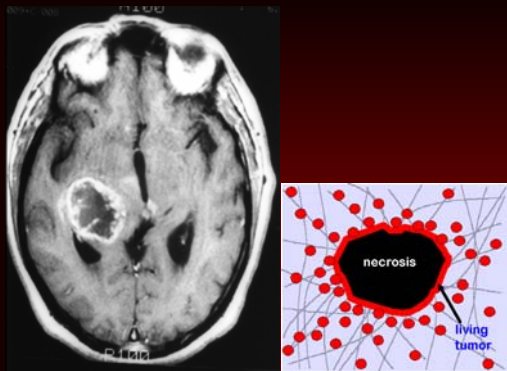

Pseudopalisading Necrosis



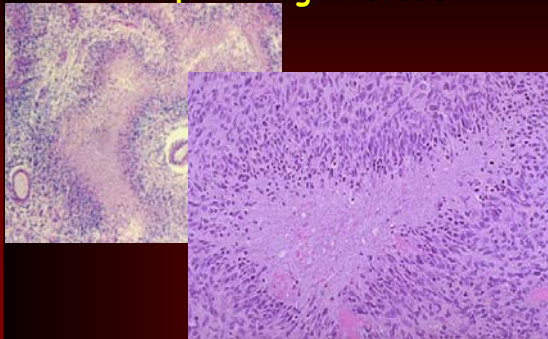

Pseudopalisading

GBM: 5-15% are Multifocal



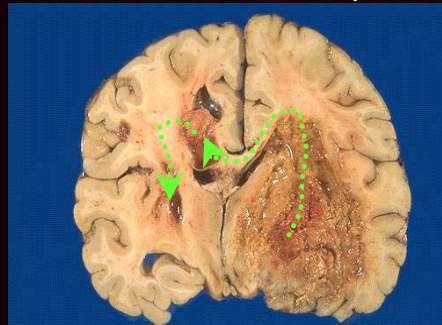

Terrorist Cells Infiltrate Brain

Radiology - <http://rad.usuhs.mil>



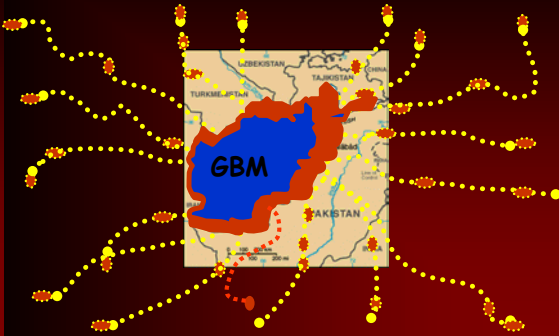

GBM on Surface

Radiology - <http://rad.usuhs.mil>



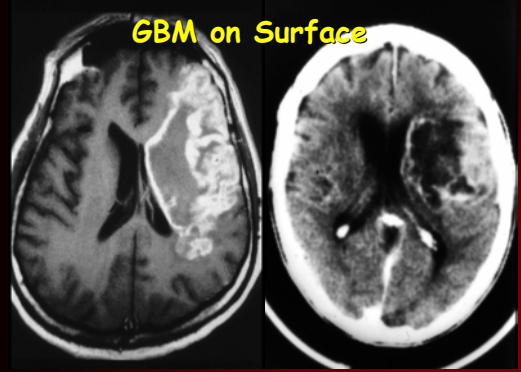

Early Draining Veins

Radiology - <http://rad.usuhs.mil>



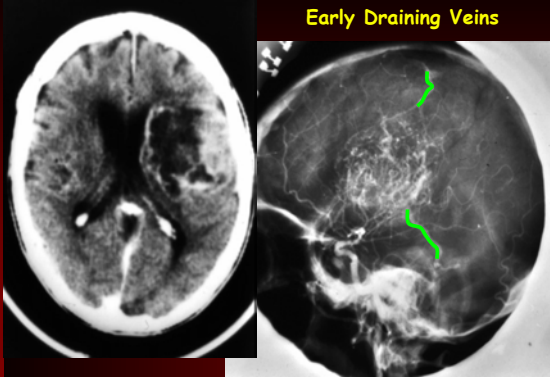

Glioblastoma Multiforme

Radiology - <http://rad.usuhs.mil>



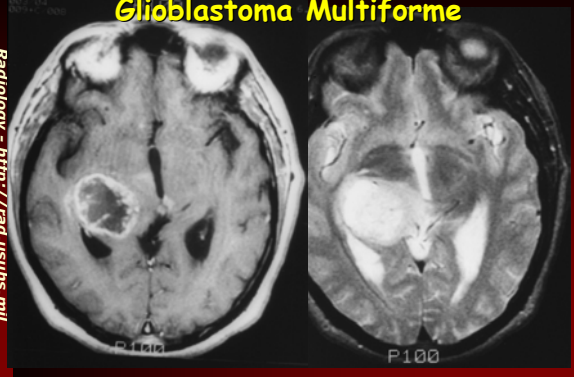

Glioblastoma Multiforme

Radiology - <http://rad.usuhs.mil>

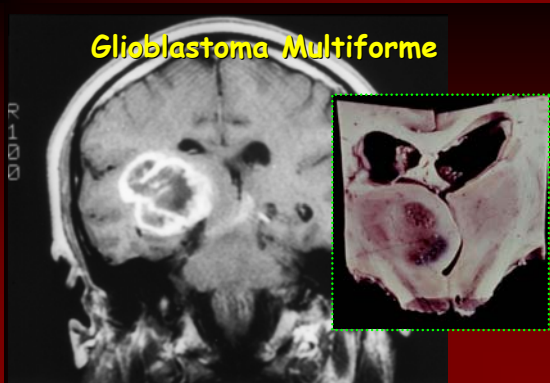

New Tools for Grading and Staging

- Radiology
 - Perfusion - rCBV
 - Diffusion and DTI
 - Spectroscopy
 - PET/SPECT
 - Monoclonal Ab.
- Pathology
 - Labeling Index
 - Chromosomes
 - Histochemical
 - Electron Microscopy

Radiology - <http://rad.usuhs.mil>

MR Perfusion Imaging



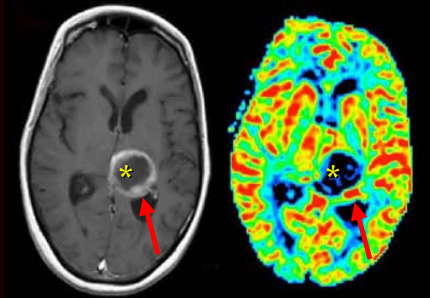

Glioblastoma Multiforme

Courtesy of James Provenzale, Duke University

DTI and Tumor Imaging



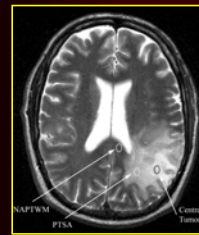

T2



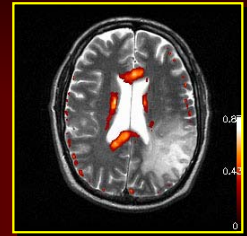

DTI

From: J. Burdette and Neeraj Chopuri, WFU

DTI and Tumor Imaging



Schematic



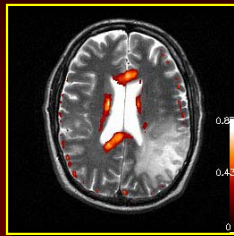

DTI

From: J. Burdette and Neeraj Chopuri, WFU

GBM Corpus Callosum



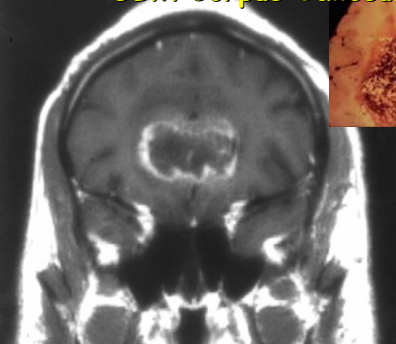

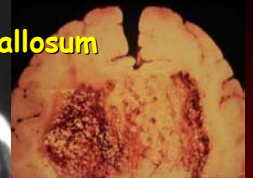

Primary CNS Neoplasms

- Primary
 - Intraaxial
 - Astrocytoma (Glioma)
 - Circumscribed
 - Diffuse
 - Lymphoma
 - Neuronal
 - Extraaxial
 - Meningioma
 - Schwannoma
 - Pituitary

Deep Periventricular Lesions



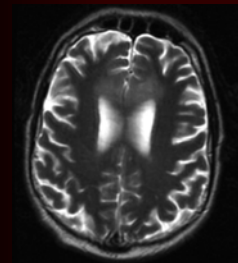

T2W



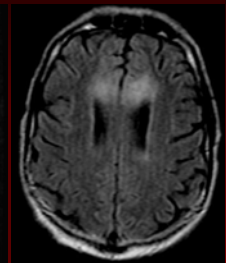

FLAIR

Courtesy V. Mathews, IA

PCNSL: Immunocompetent



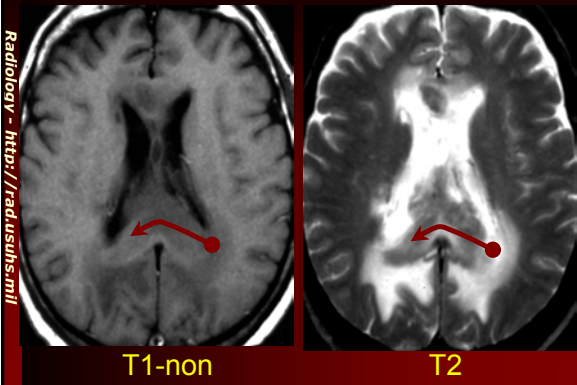

CNS Lymphoma

- Usually Parenchymal and paracentral
 - HUGS the Ventricles
- **Small Round Blue-cell Tumor**
 - CT => Fluffy high density lesions
 - MR => Gray matter (or lower) Signal
- Multifocal
- Rings are undulating and irregular
- Hypermetabolic (SPECT, Thallium)

PCNSL



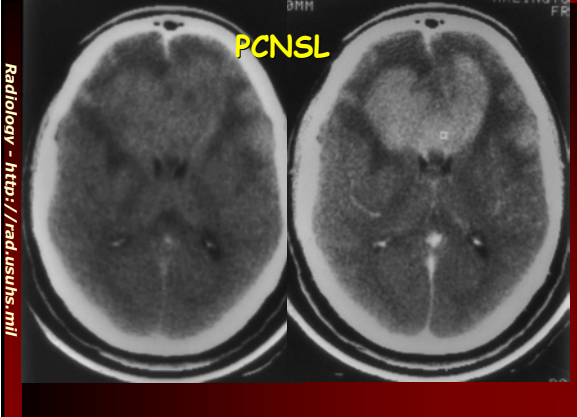

Micro Pathology

- DENSELY CELLULAR
- Perivascular infiltration
- Increased RETICULIN fibers
- HIGH N/C (nuclear/cytoplasm)
- **Small Round Blue Cell Tumor**
- High attenuation/low signal intensity

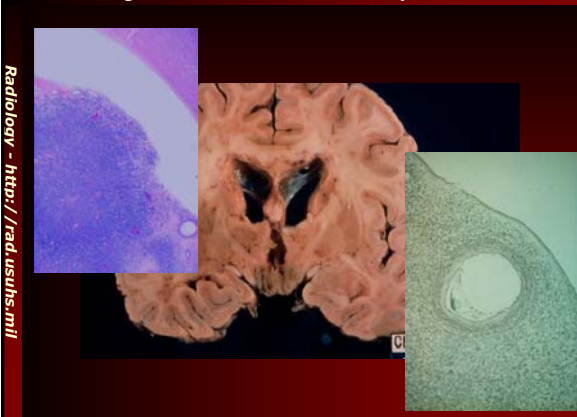

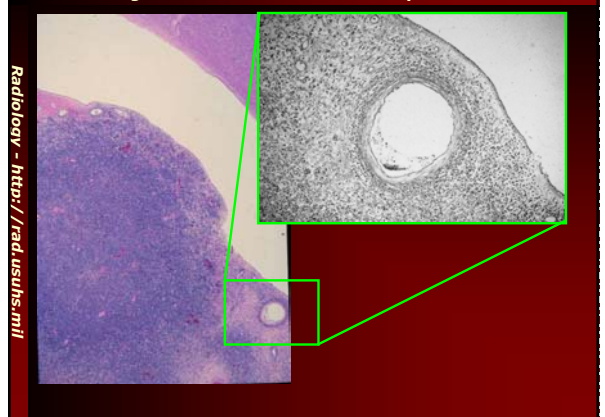

Small Round Blue Cell Tumor

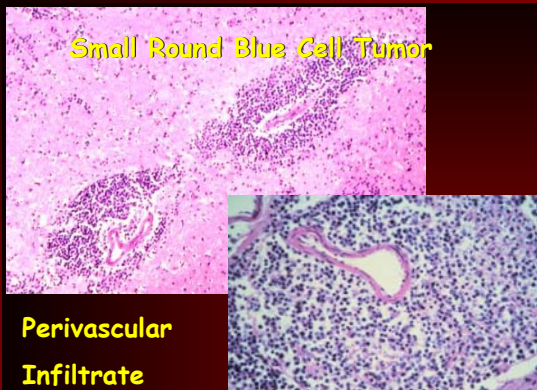

Perivascular
Infiltrate

CT - Hyperdense



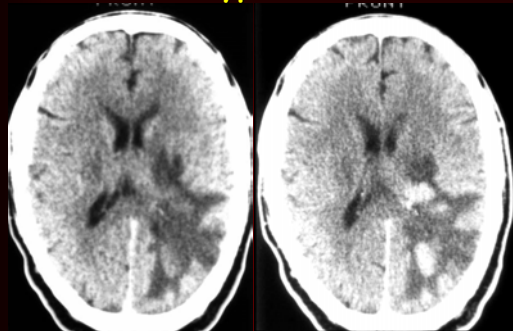

MR - Hypointense



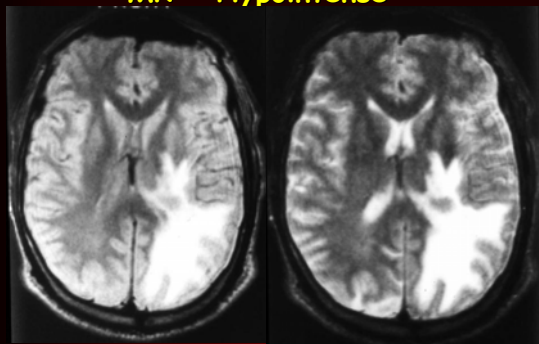

RIM PHOMA



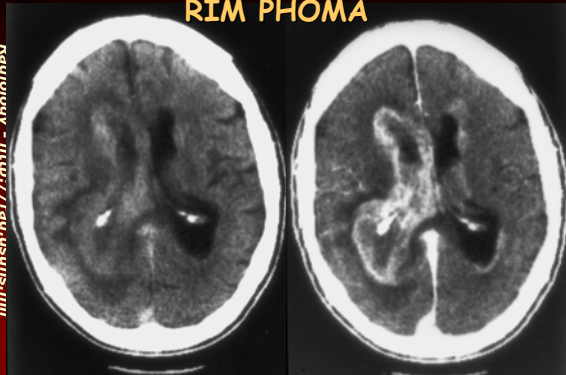

Rimphoma: It HUGS the Ventricles

RIM PHOMA



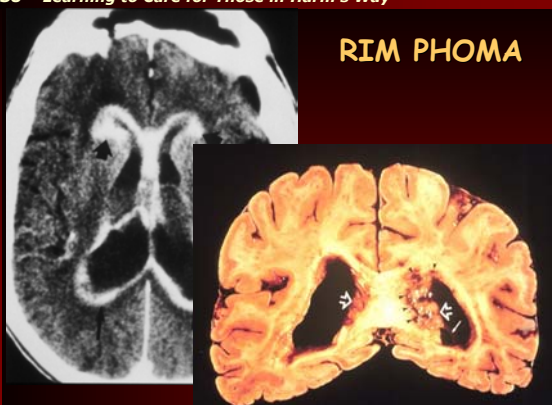

PCNSL: NI vs. AIDS

Radiology - <http://rad.usuhs.mil>

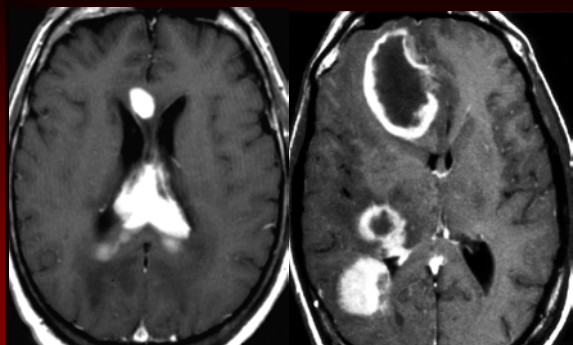

T1-gad

T1-gad

Lymphoma - Hypointense

Radiology - <http://rad.usuhs.mil>



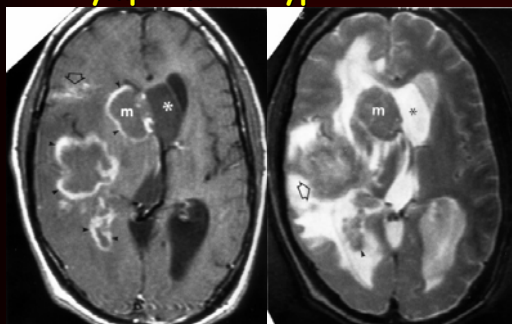

Lymphoma - Undulating

Radiology - <http://rad.usuhs.mil>



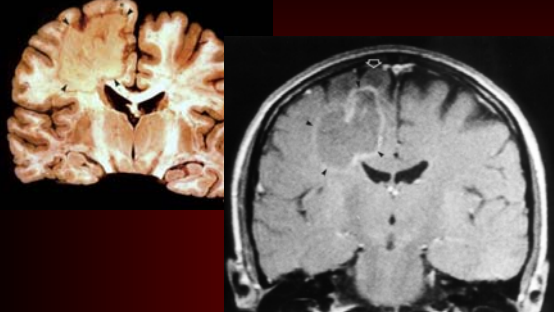

Lymphoma - Undulating

Radiology - <http://rad.usuhs.mil>



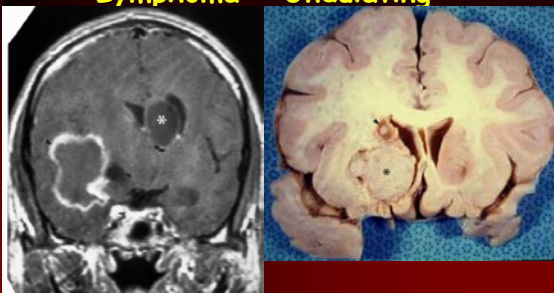

Relapse after Tx

Radiology - <http://rad.usuhs.mil>

