

Cross-Sectional Anatomy: Abdomen and Pelvis

James G. Smirniotopoulos, M.D.
Radiology and Radiological Sciences
Uniformed Services University
of the Health Sciences
Bethesda, MD
james-smirnio@usuhs.mil

Educational Objectives

- Learn to navigate axial slices
- Focus on Genitourinary
 - KUB (kidney - ureter - bladder)
- Differences between male and female
- Basic locations
 - Bladder
 - Prostate or Uterus
 - Rectum
- Major joints
 - Sacroiliac
 - Hip
 - Pubic symphysis



There is a Lot to Remember

Three Cylinders

- Spine
- Abdominal Aorta
- Inferior Vena Cava



Three Cylinders



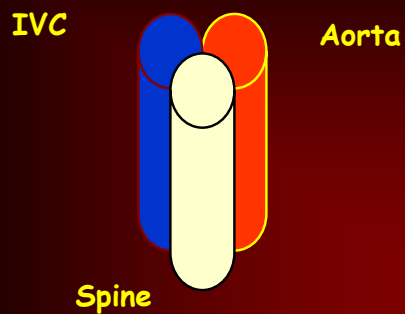

Three Cylinders



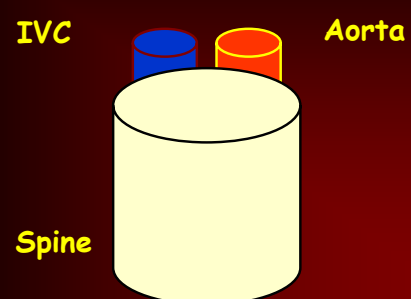

Three Cylinders and Abdomen



Three Cylinders and Abdomen



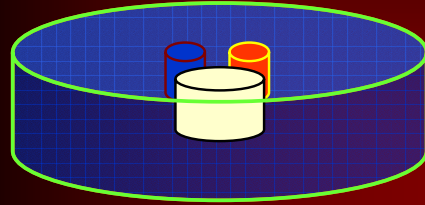

Three Cylinders and Abdomen

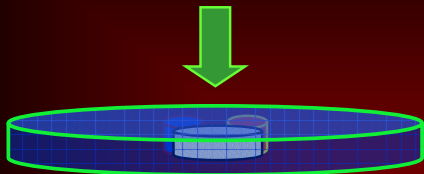

Three Cylinders and Abdomen



Abdomen: Plain "Film"



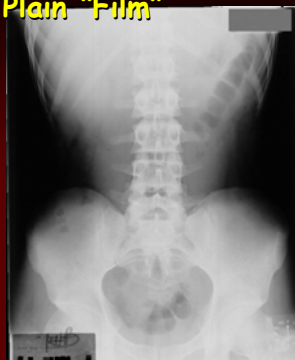

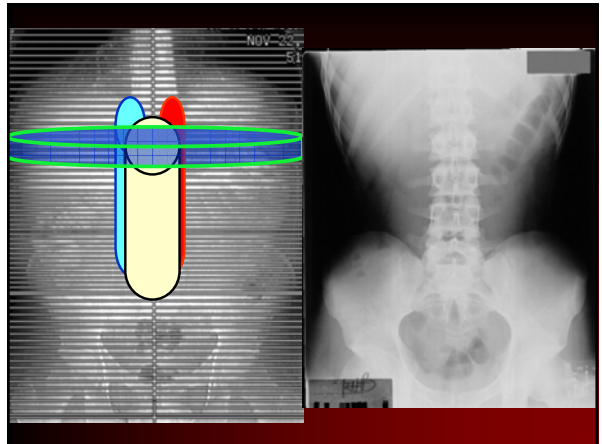

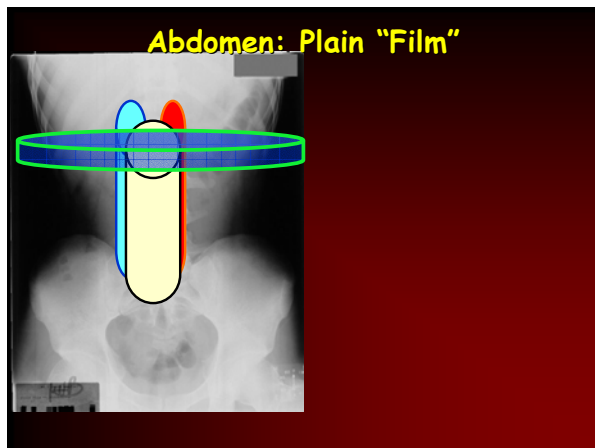

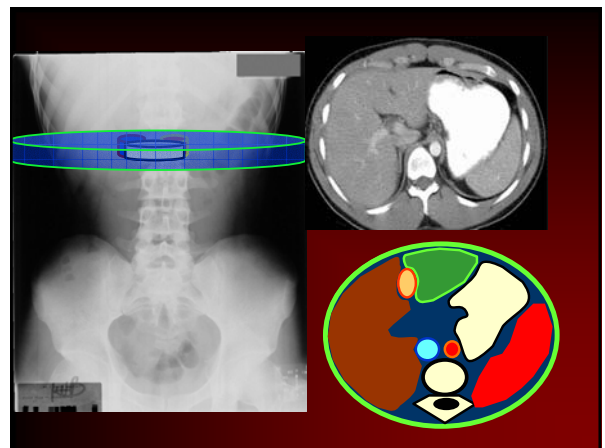

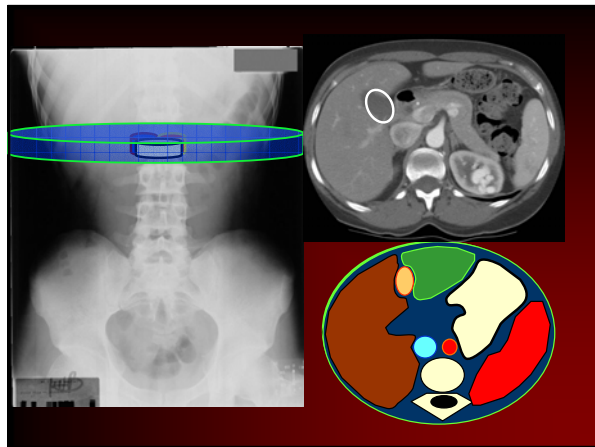

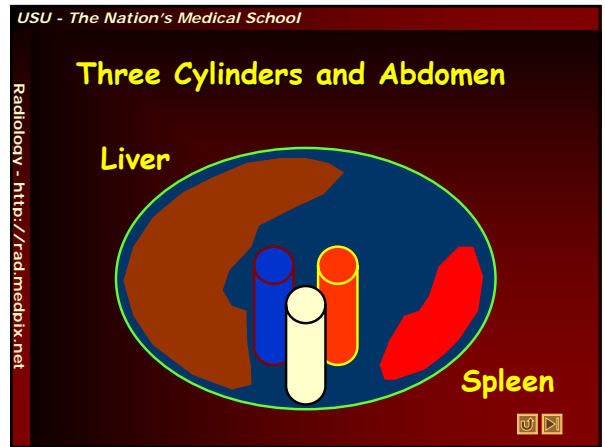

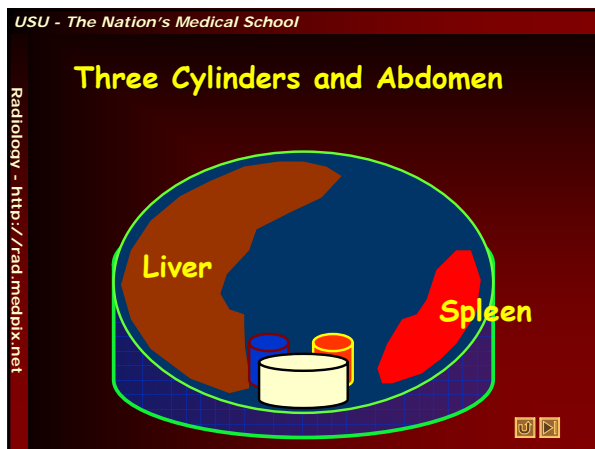

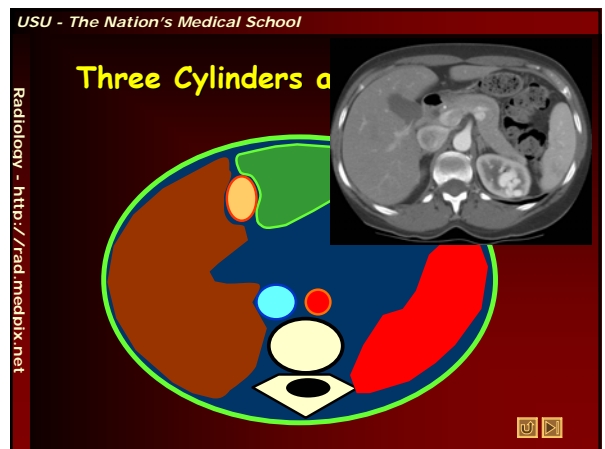

Retroperitoneum: Contents

- Kidneys
- Adrenal glands
- Aorta and IVC
- Lymph nodes
- Pancreas
- Duodenum
- Colon(Asc + Desc)
- Fat



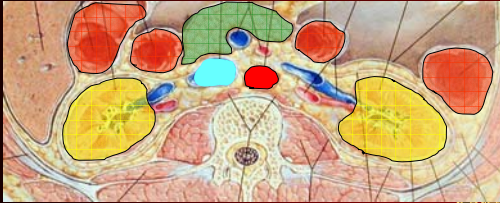

Kidneys

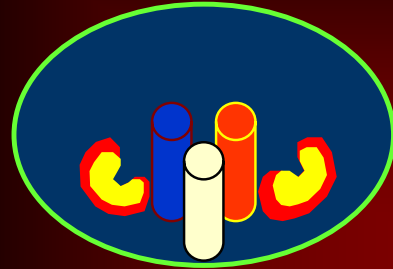

Kidneys



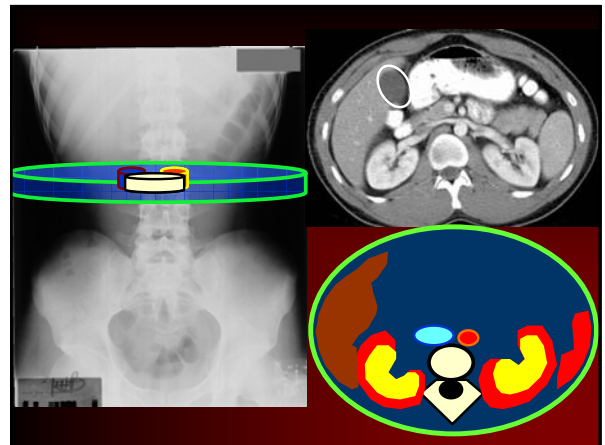

The Kidneys

- Morphology
- Physiology
- Pathology

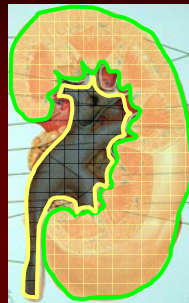

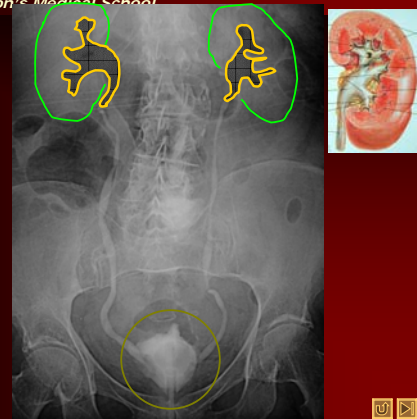

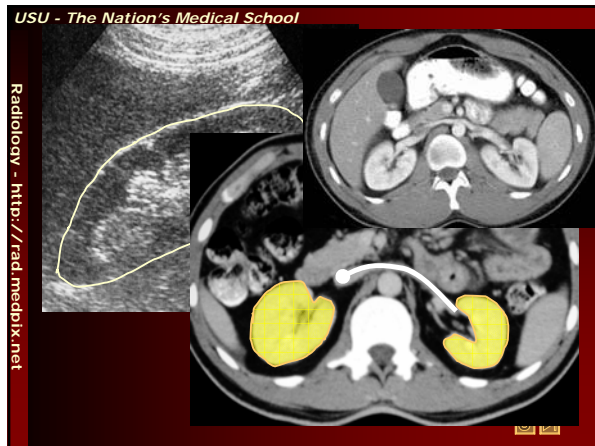

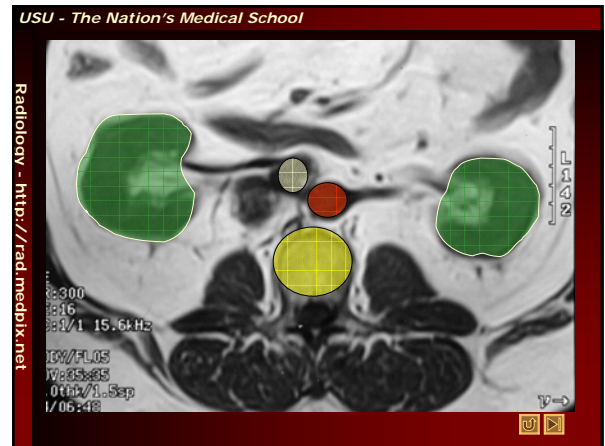

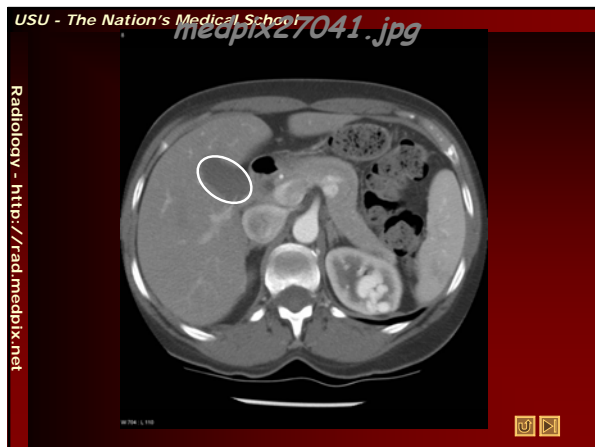

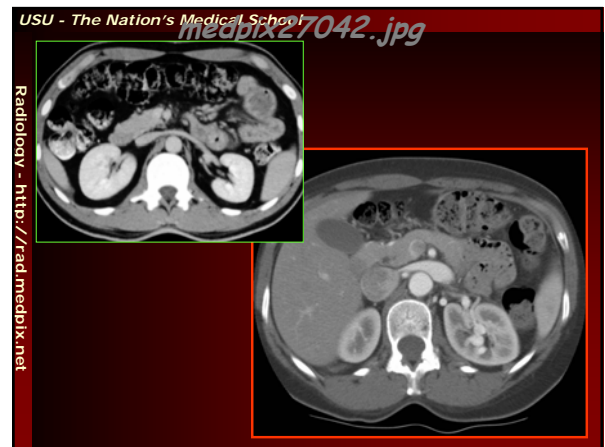

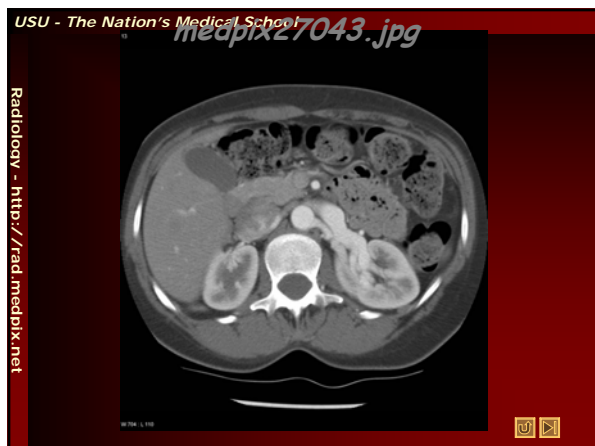

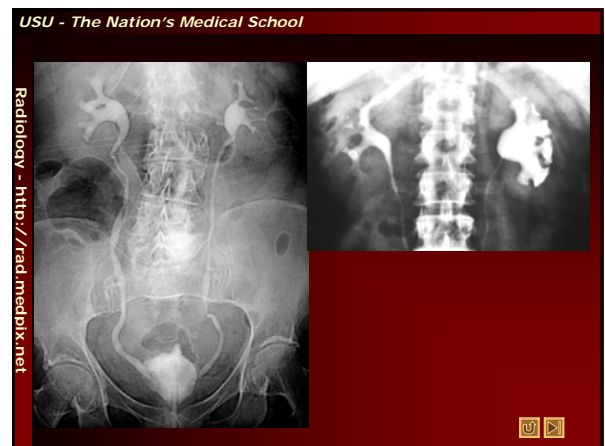

Intravenous Pyelogram



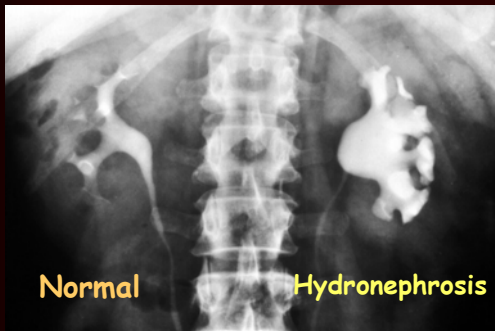

Hydronephrosis

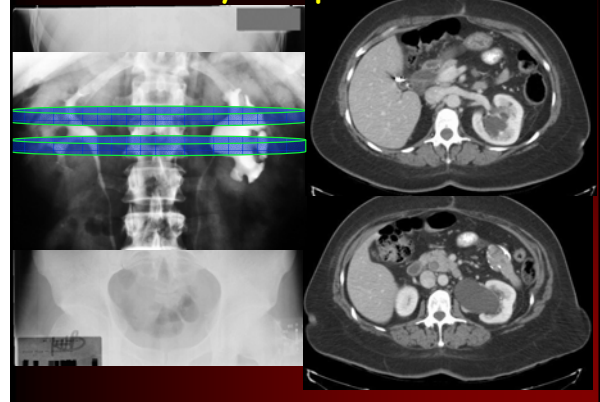

Hematuria and Flank Pain



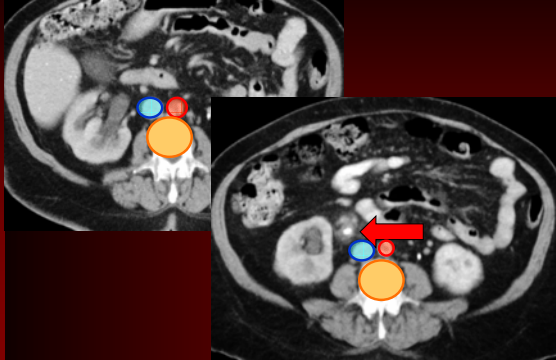

Pt w/hematuria

Renal Cell Carcinoma

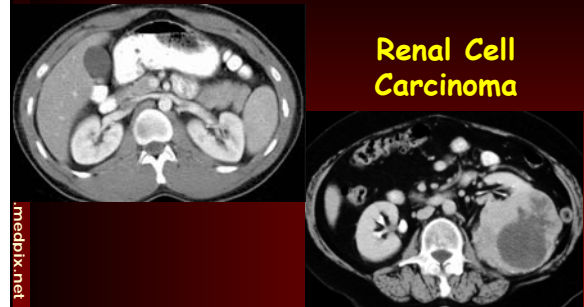

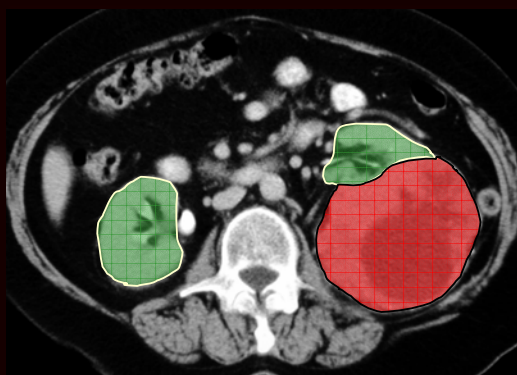

Hypertension

Adrenal Mass









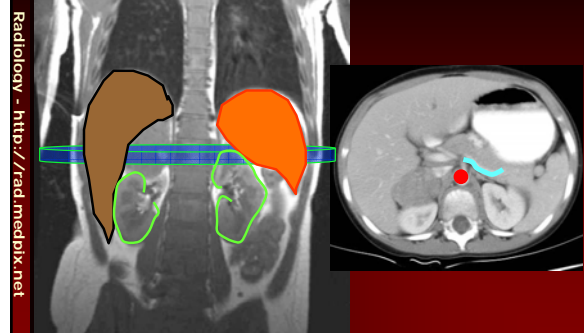

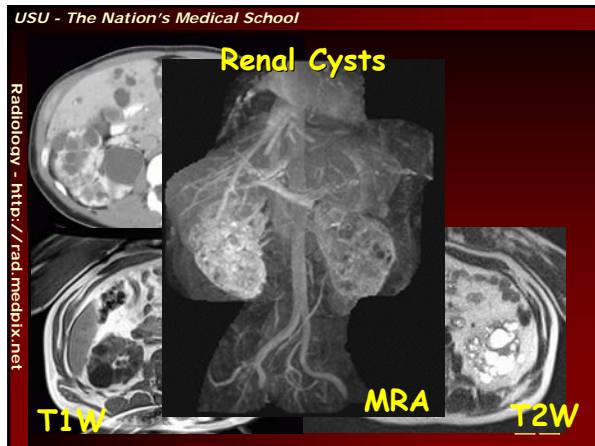

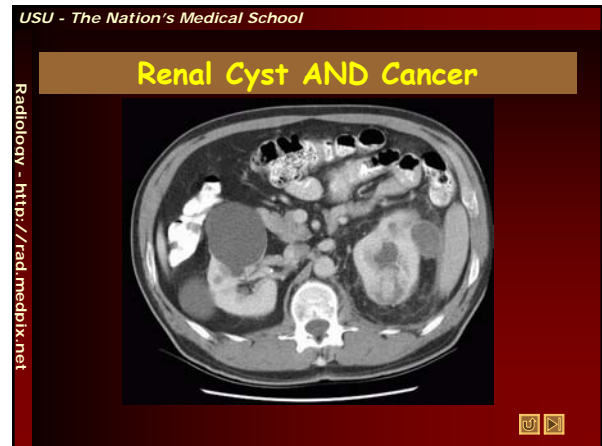

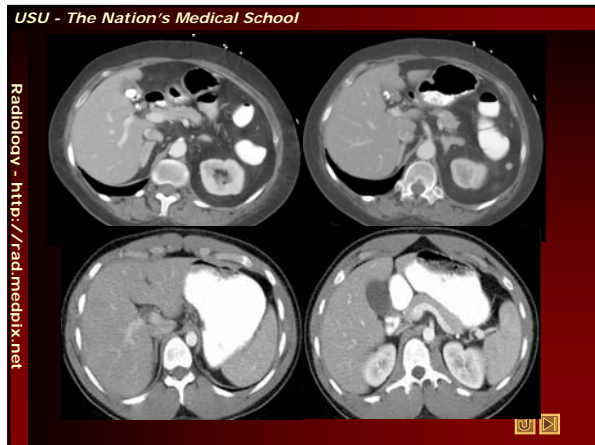

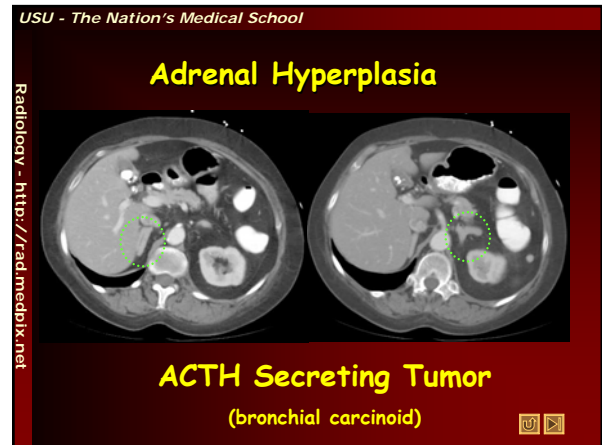

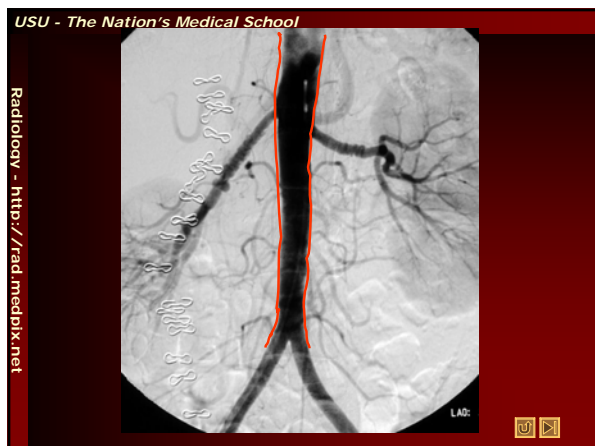

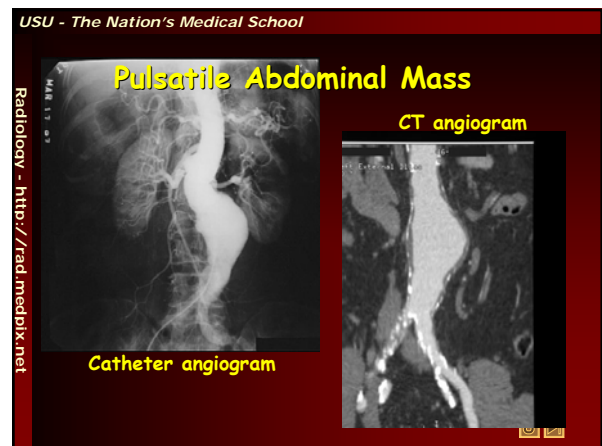

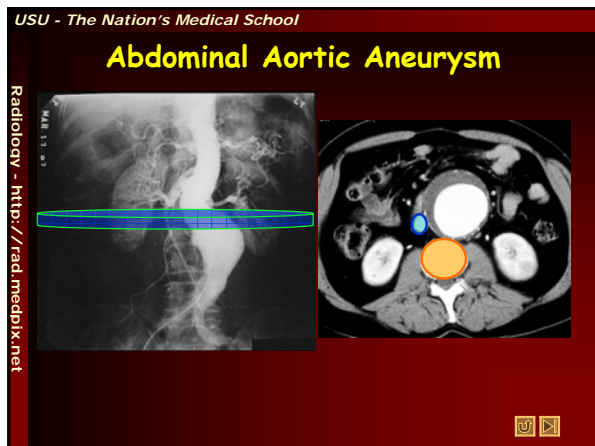

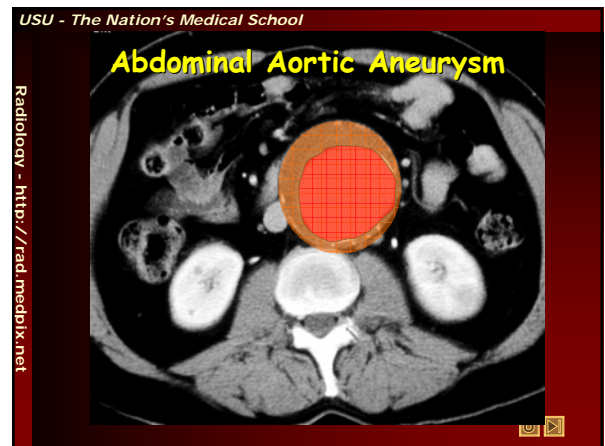

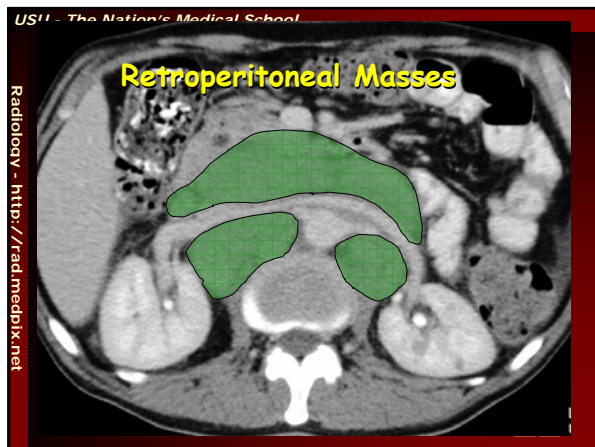

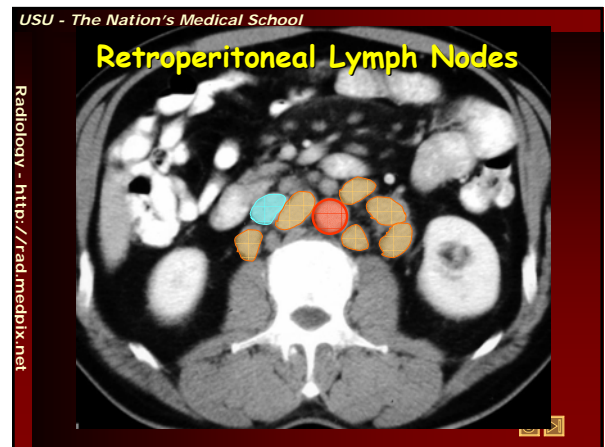

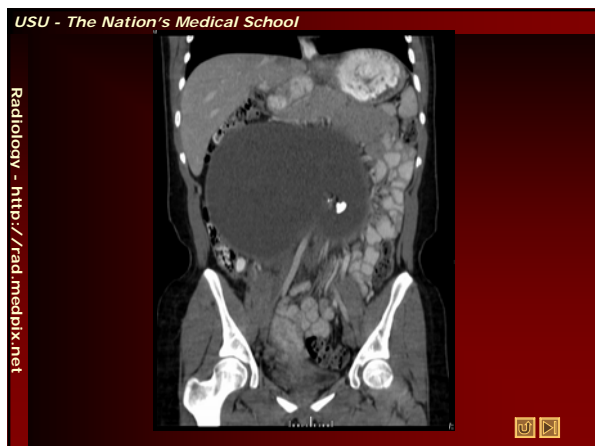

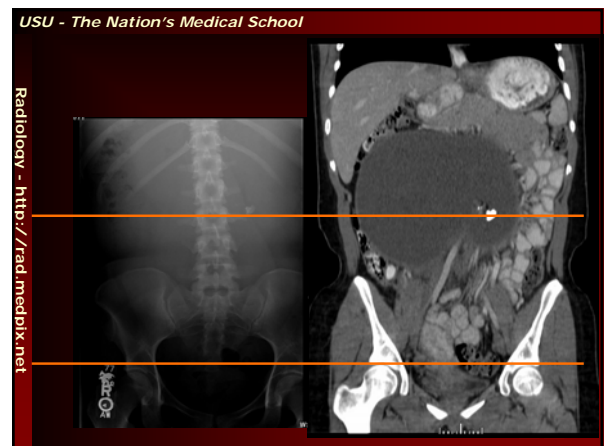

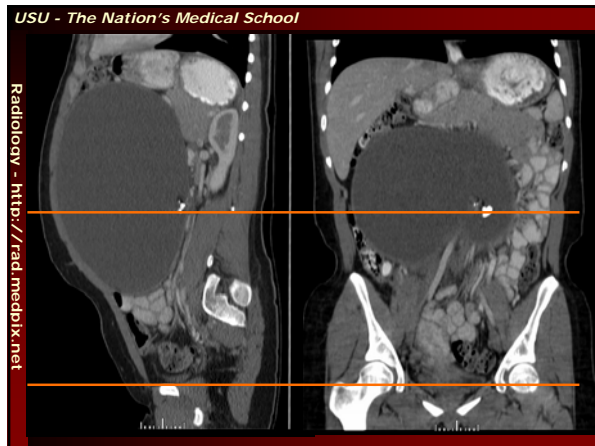

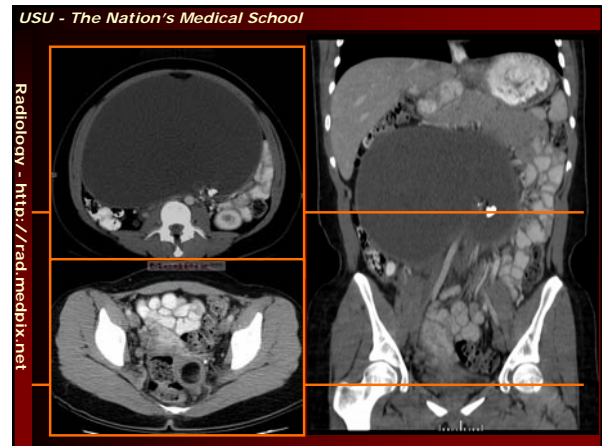

USU - The Nation's Medical School

Radiology - <http://rad.medbox.net>

Pelvic Structures

- Bone
- Genitourinary
- Gastrointestinal
- Vascular and Nervous System

USU - The Nation's Medical School

Radiology - <http://rad.medbox.net>

Pelvic Structures

- Bone
 - Axial - Sacrum and coccyx
 - Iliac, ischium, pubis
- Genitourinary
- Gastrointestinal
- Vascular and Nervous System

USU - The Nation's Medical School

Radiology - <http://rad.medbox.net>

Pelvic Structures

- Bone
- Genitourinary
 - Ureters and Bladder
 - Prostate, seminal vesicle, testis, penis
 - Uterus, ovary, fallopian tube, vagina
- Gastrointestinal
- Vascular and Nervous System

USU - The Nation's Medical School

Radiology - <http://rad.medbox.net>

Pelvic Structures

- Bone
- Genitourinary
- Gastrointestinal
 - Illium, cecum, appendix
 - Sigmoid colon and rectum
- Vascular and Nervous System

Pelvic Structures

- Bone
- Genitourinary
- Gastrointestinal
- Vascular and Nervous System
 - Iliac vessels
 - Sacral plexus and sciatic nerve
 - Femoral vessels



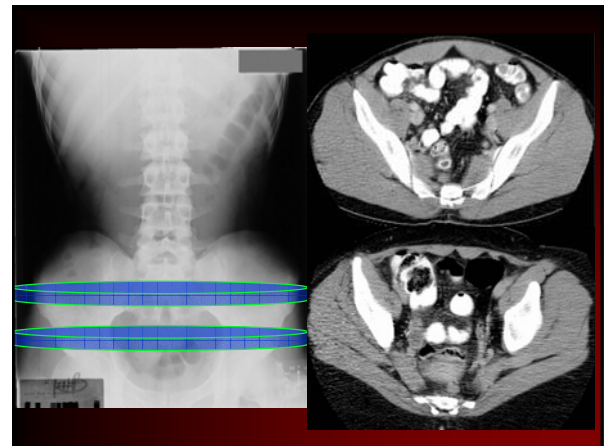

Pelvis - Schematic

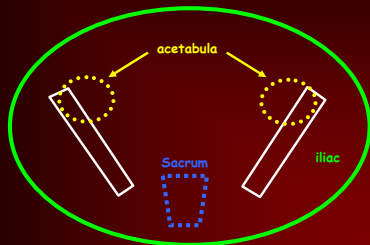

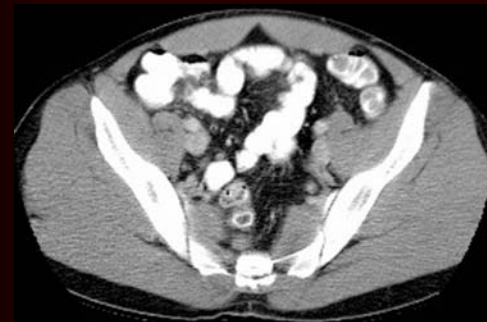

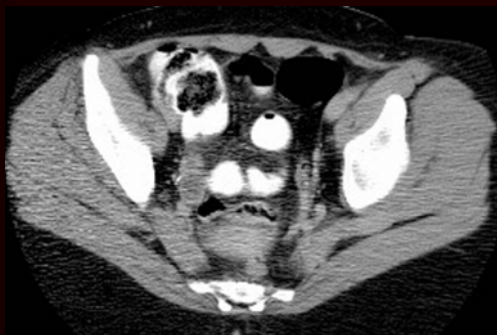

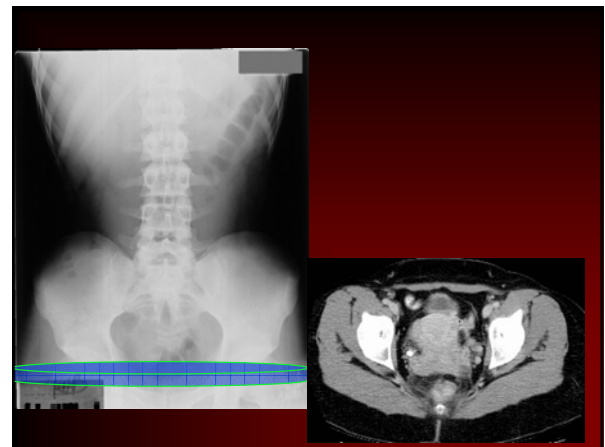

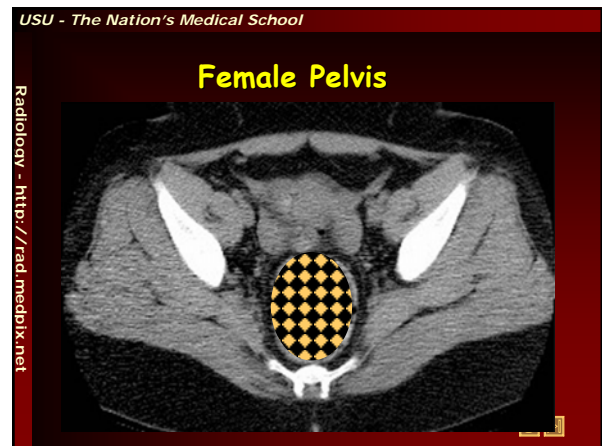

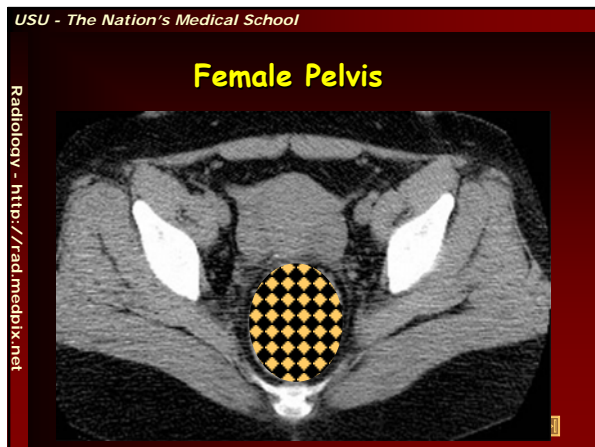

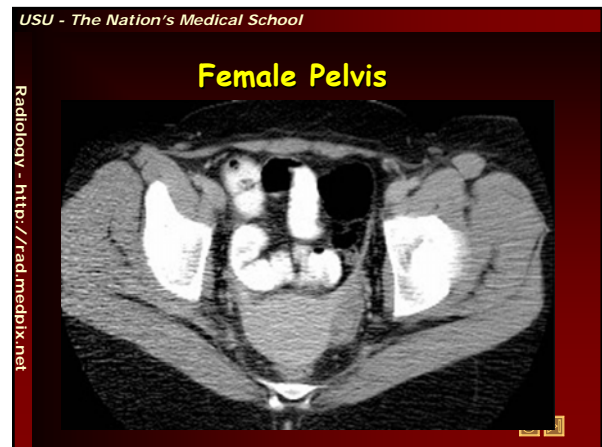

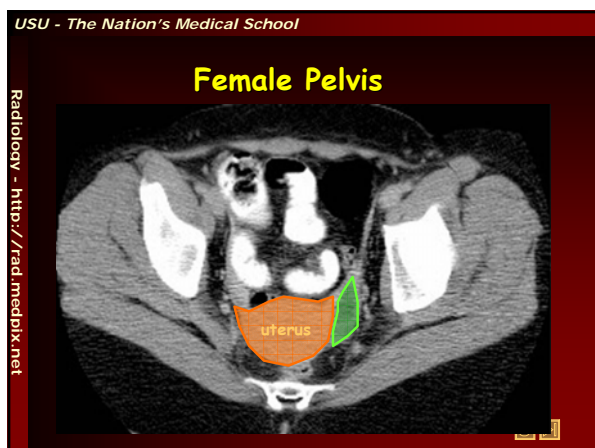

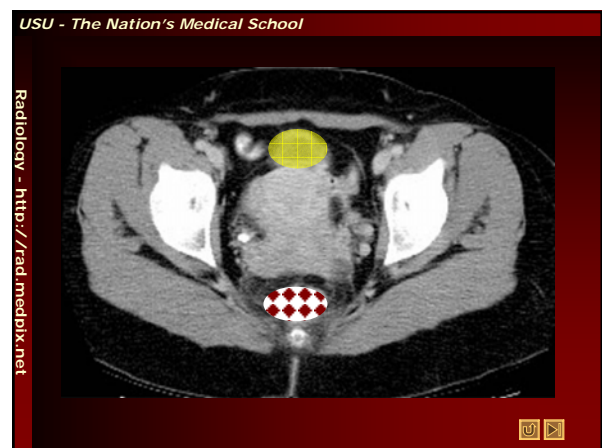

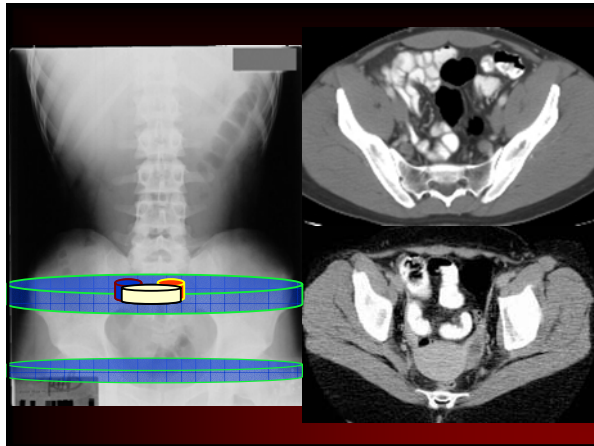

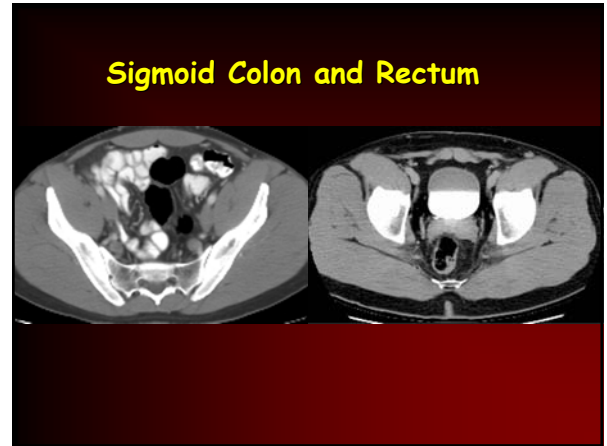

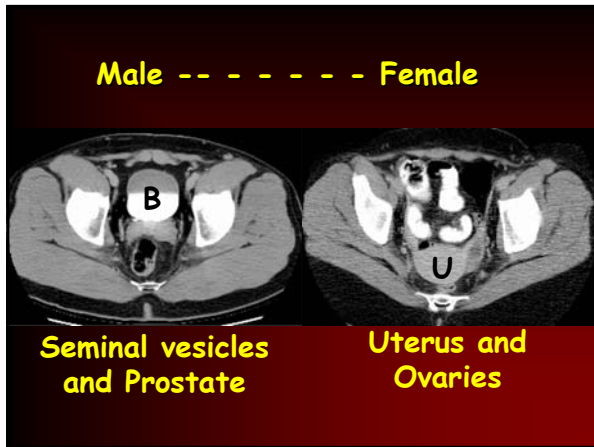

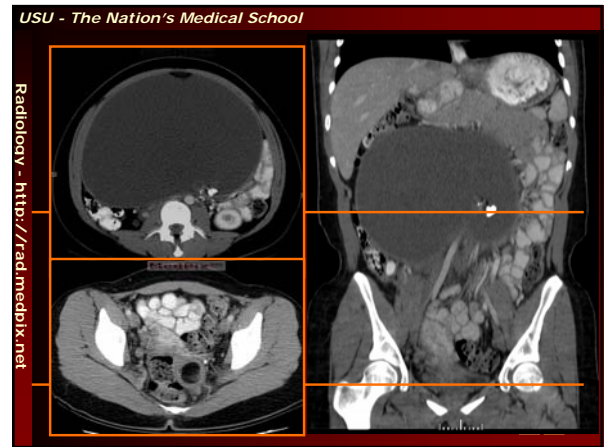

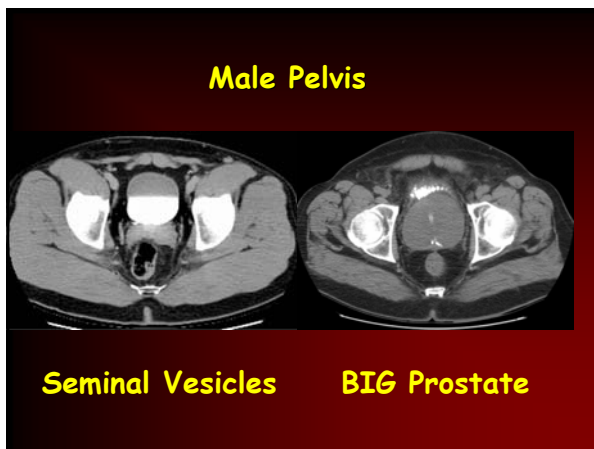

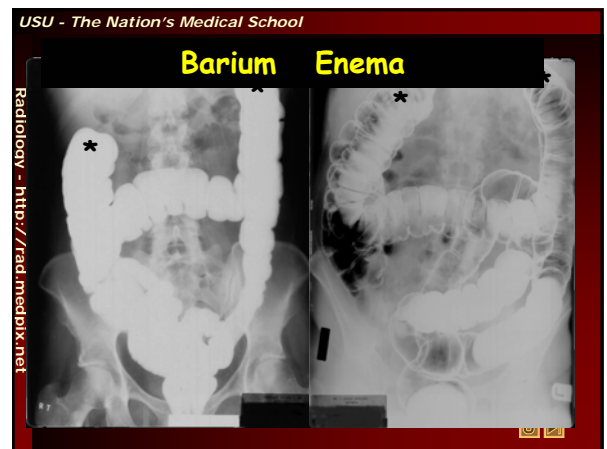

Constipation and Blood in Stool

Radiology - <http://rad.medicpix.net>



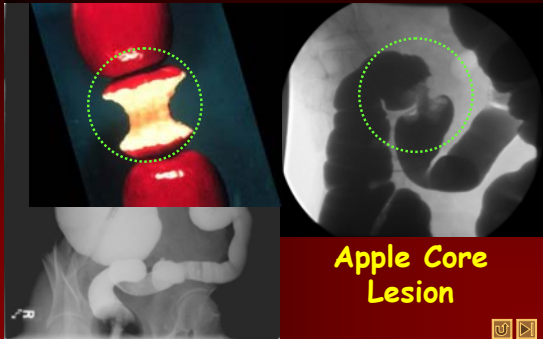

Apple Core Lesion



Malrotation

Radiology - <http://rad.medicpix.net>



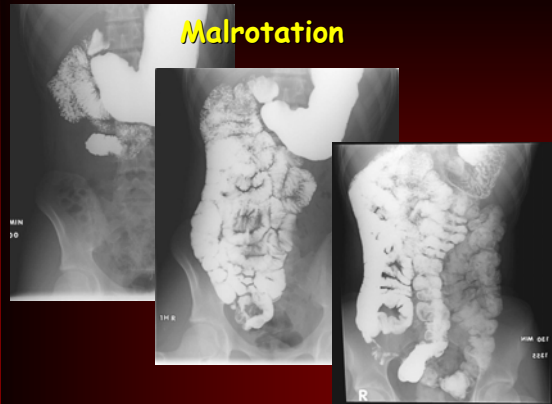

Malrotation

Radiology - <http://rad.medicpix.net>



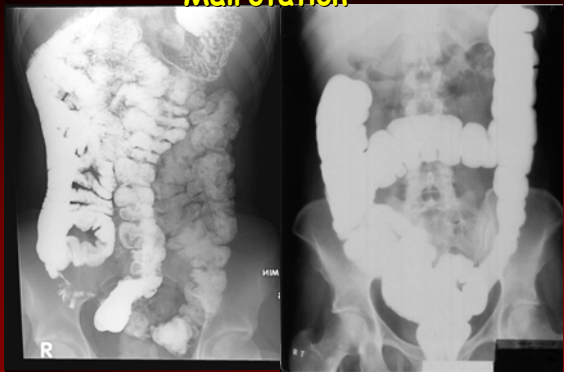

Identify Foreign Bodies

Radiology - <http://rad.medicpix.net>



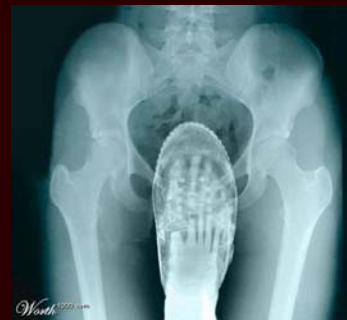

Summary and Review

Radiology - <http://rad.medicpix.net>





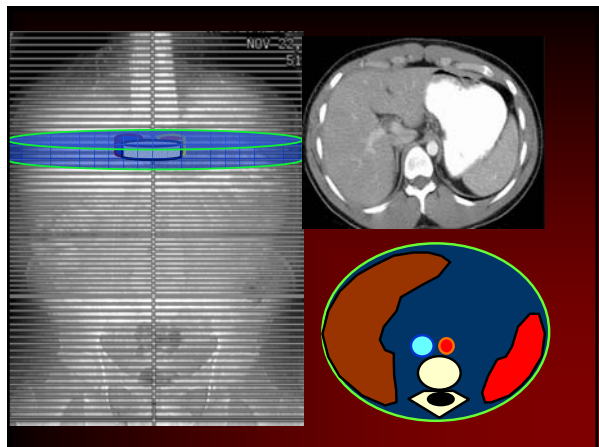

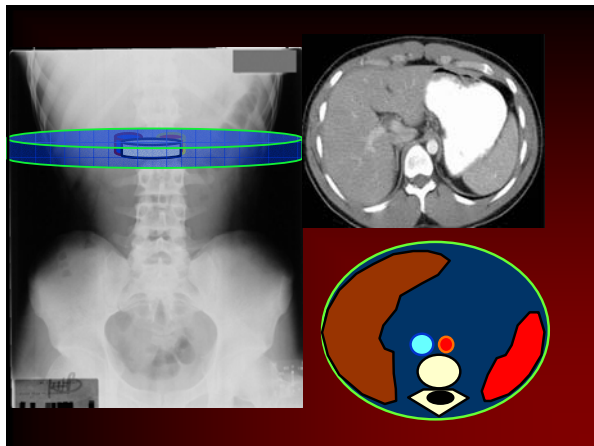

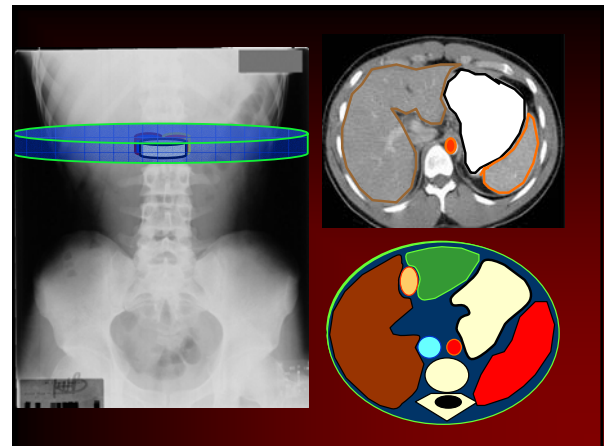

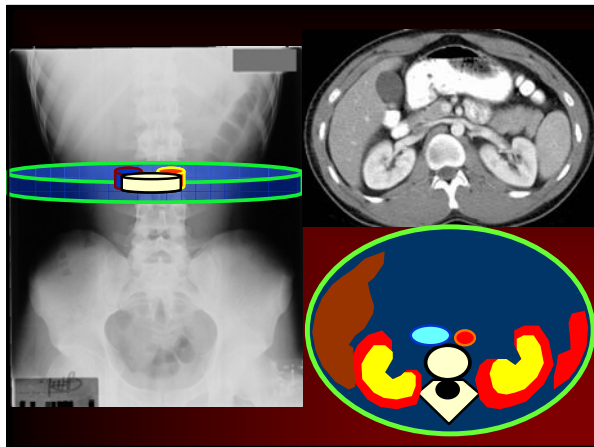

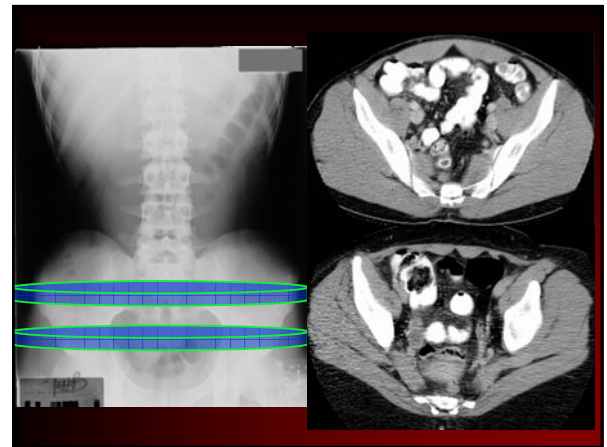

USU - The Nation's Medical School

So, When you look at Scans

Radiology - <http://rad.medbox.net>

Ask Questions!

USU - The Nation's Medical School

Happy Thanksgiving !!

Radiology - <http://rad.medbox.net>

WE'D LOVE TO STAY FOR DINNER, BUT THERE'S A SALE AT K-MART